РЕФРАКЦИЯ. АККОМОДАЦИЯ

EMMETROPIA, MYOPIA, AND HYPEROPIA

Emmetropia

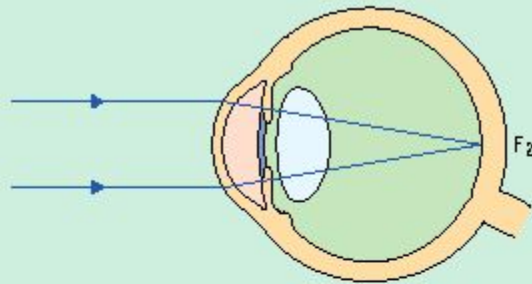

Myopia

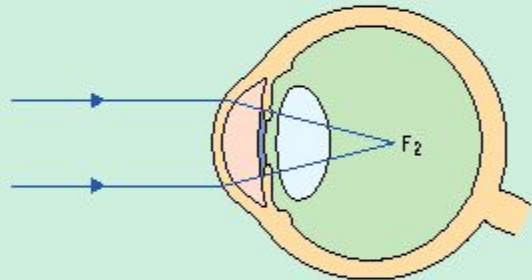

Hyperopia



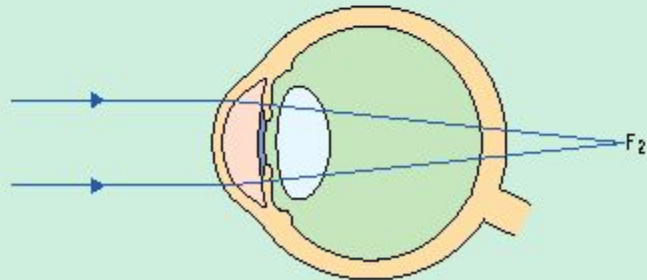

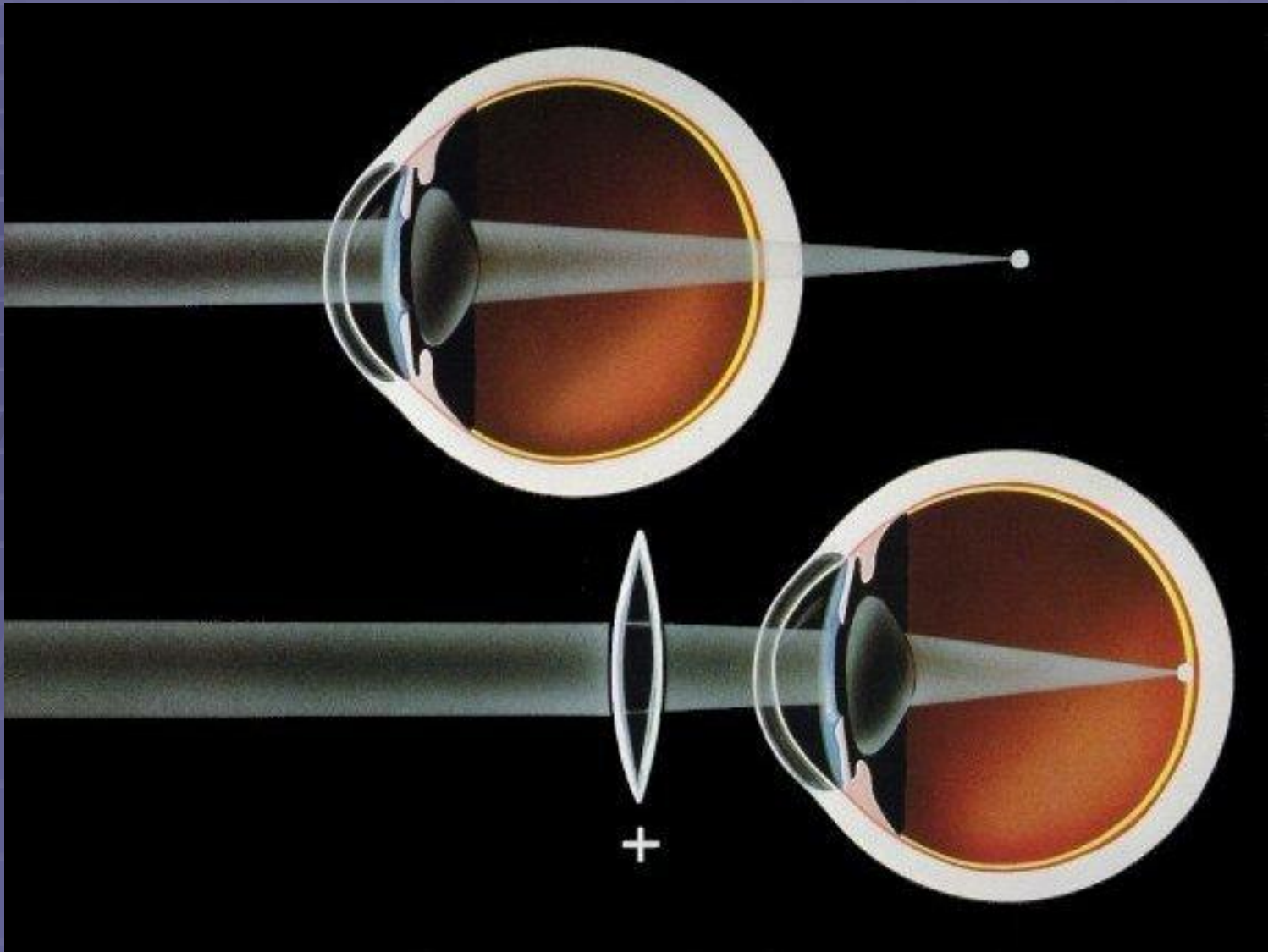

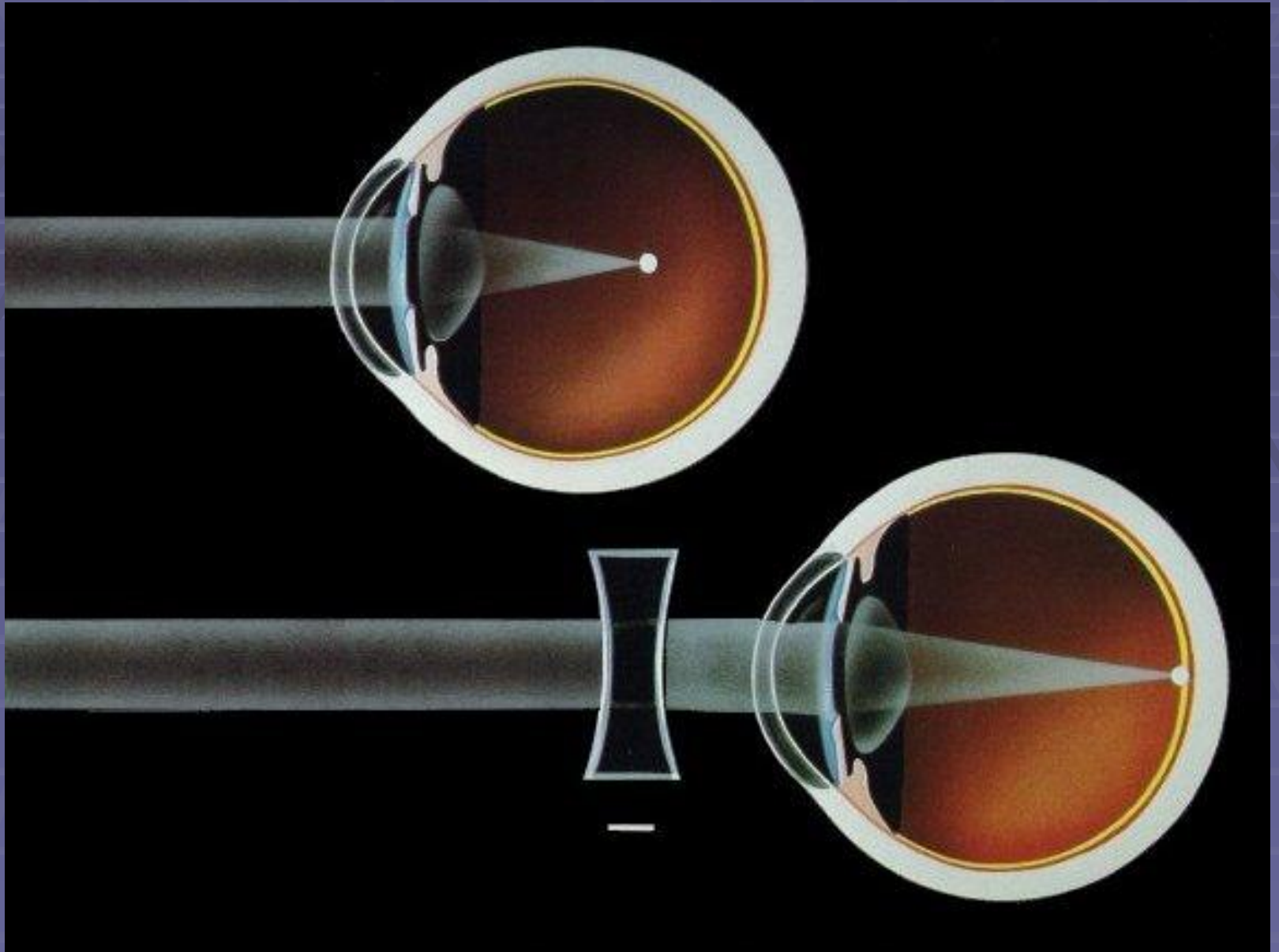

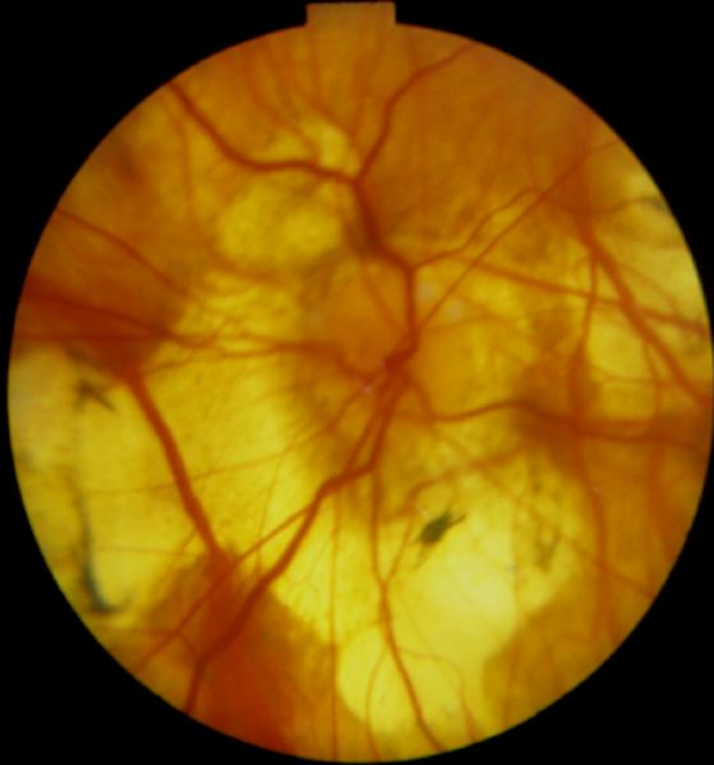

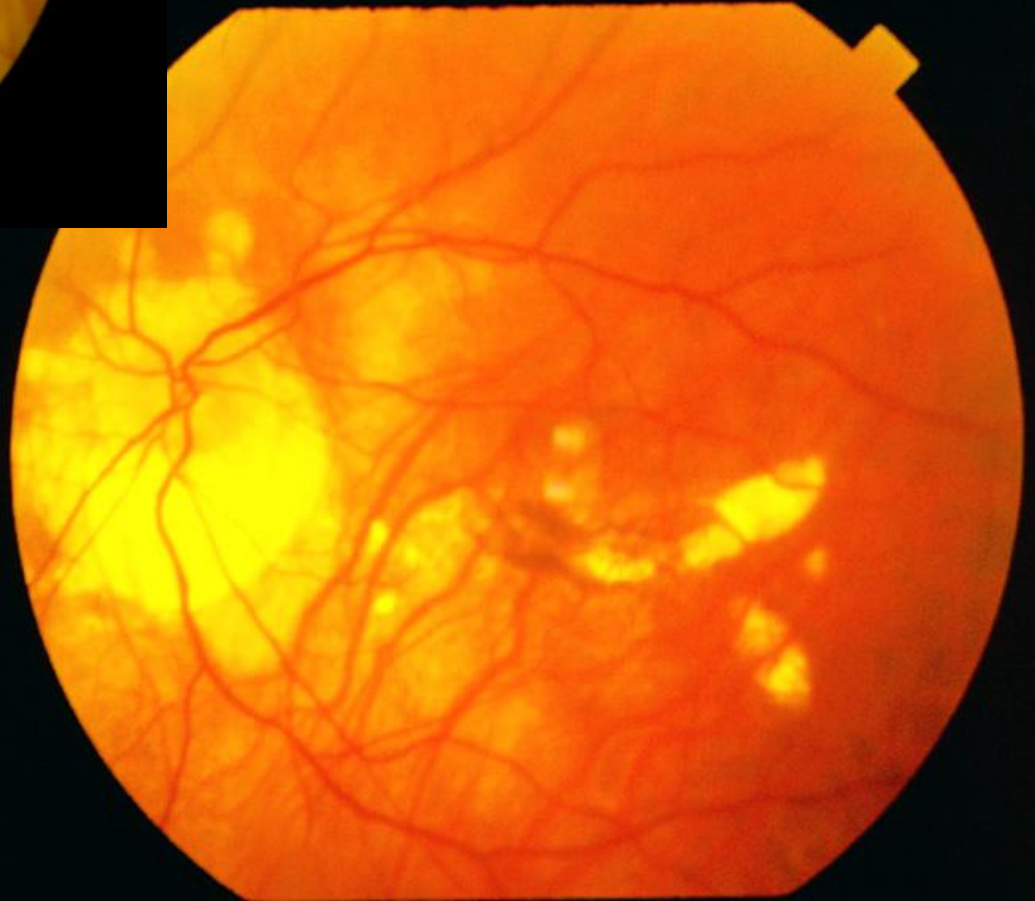

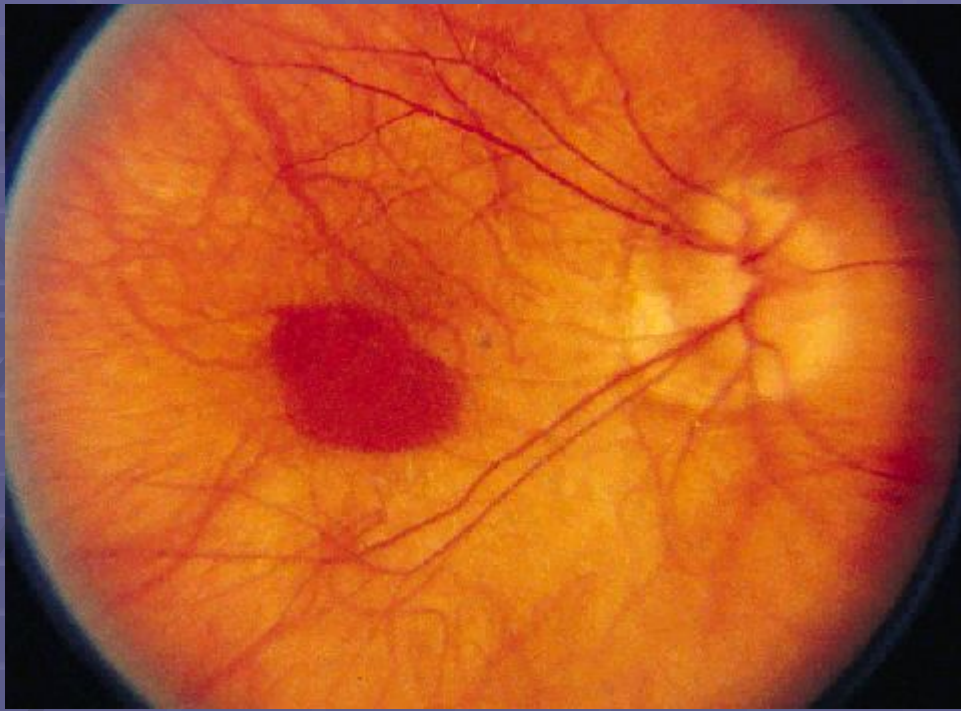

LASER IN SITU KERATOMILEUSIS

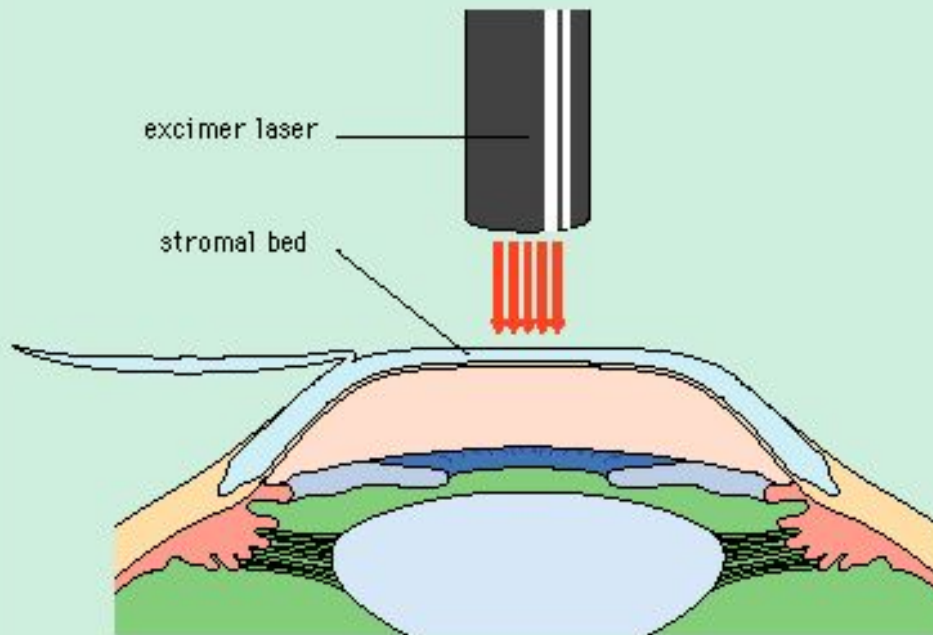

LASER-ASSISTED STROMAL IN SITU KERATOMILEUSIS

Flap lifted from eye



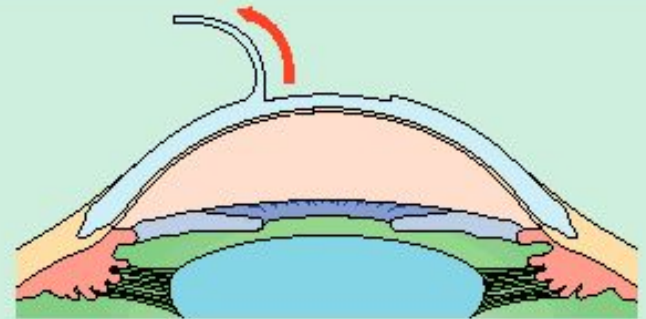

Lenticle removed using laser light



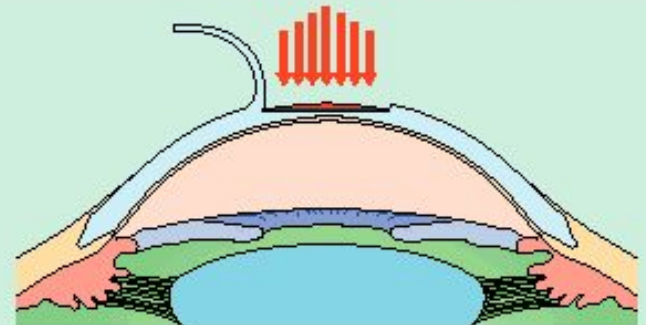

Flap sewn back down

