Clinical anatomy of abdominal cavity



Abdominal cavity



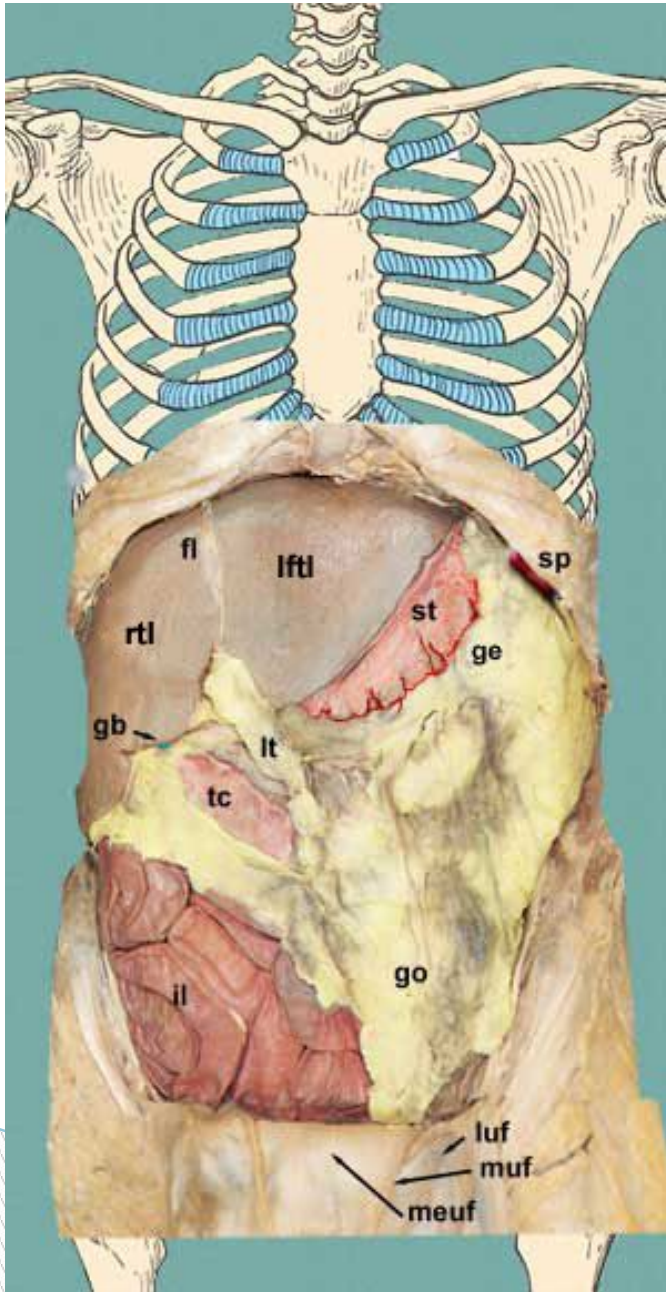

- Liver in the upper right quadrant of the cavity. It is separated into right and left lobes by the falciform ligament (fl).
- the tip of the gall bladder (gb) hanging down under the margin of the liver
- stomach (st) in the upper left quadrant
- a small edge of the spleen (sp) in the upper left quadrant
- greater omentum (go) covering most of the abdominal structures
- small intestines (ileum) (il) in the lower right quadrant
- sometimes the transverse colon (tc) can be seen through a thin portion of the greater omentum.

Upper storey

- borders:
 - superior: inferior surface of diaphragm
 - Inferior: mesocolon transversum
 - Contents: hepatic bursa, pregastric bursa, omental bursa, liver, stomach, gall bladder, spleen, adrenal glands, superior poles of the kidneys, superior part of duodenum, abdominal aorta, inferior vena cava
- 

Inferior storey

- Borders:
- Superior: mesocolon transversum
- Inferior: inlet of the lesser pelvis
- contents:
- Right & left paracolic canals
- Right & left mesenteric sinuses
- Mesentry
- Sigmoid mesocolon
- Duodenojejunal recess
- Superior and inferior ileocaecal recesses
- Large and small intestines

peritoneum

- After cutting through the abdominal wall, if you put your hand under the wall, you will be touching parietal peritoneum. If you start by putting your finger as high as possible (1), then run it along the inner aspect of the abdominal wall (2) until you reflect onto the superior surface of the urinary bladder (3), then over the uterus in the female (4), then down into the pouch of Douglas (5), again in the female, up along the anterior surface of the rectum onto the posterior abdominal wall (6) until you reach the root of the mesentery of the small intestine.
- From here you follow the mesentery of the small intestine (7) going around its coils until you reach the other side of the mesentery back down to the posterior abdominal wall where you will cross over the horizontal part of the duodenum (8). Your finger will then travel along the inferior aspect of the gastocolic ligament (9), down the posterior surface of the greater omentum (go) to its lower border and back up along its anterior surface (11). Your finger then passes over the anterior surface of the stomach (12), along the anterior lamina of the lesser omentum (13). At this time you probably couldn't continue the trip because you would have to enter the epiploic foramen (ef) to enter the lesser peritoneal cavity (lpc) where visceral peritoneum lines this space anteriorly and parietal peritoneum posteriorly.



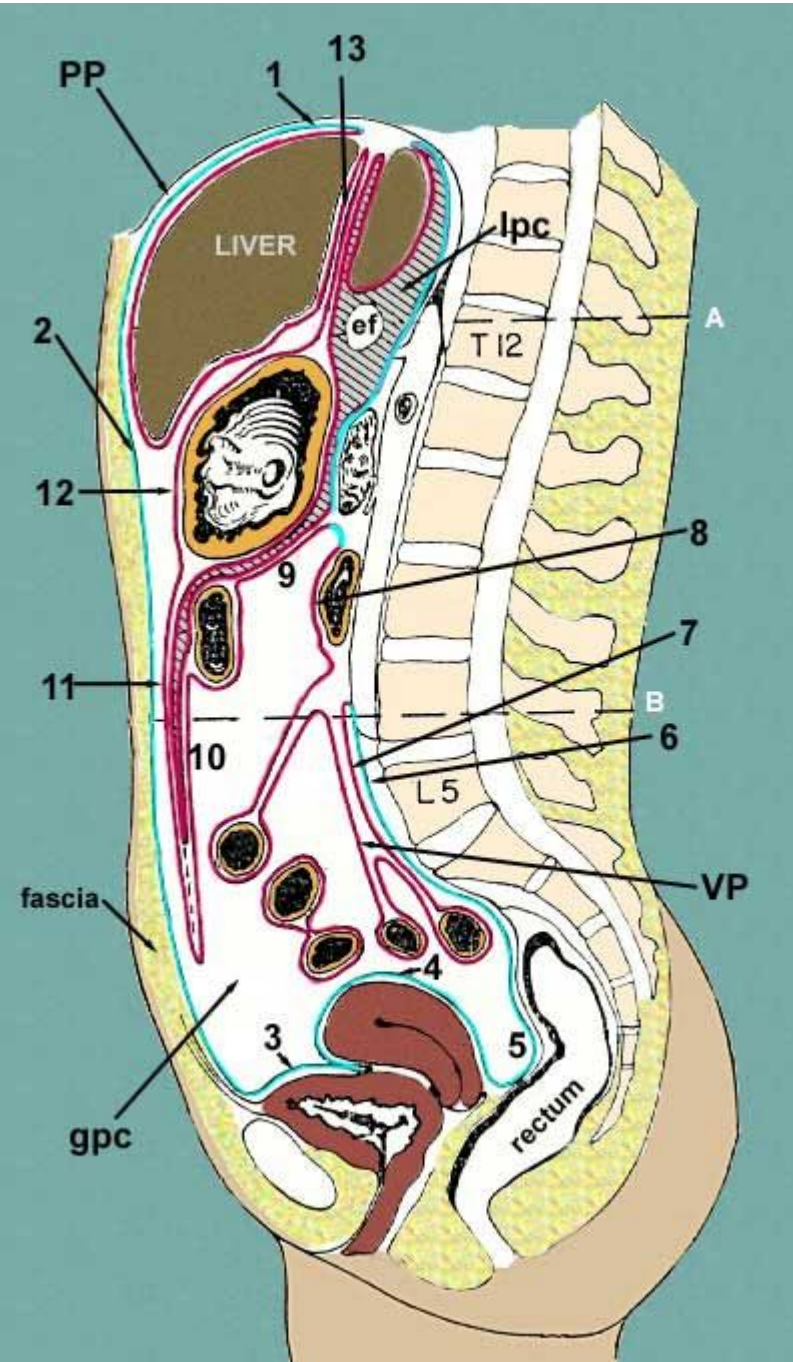

ligaments

- ▣ **lig. falciforme**
- ▣ **lig. coronarium hepatis**
- ▣ **lig. triangulare**
- ▣ **lig. hepatogastricum**
- ▣ **lig. hepatoduodenale**
- ▣ **lig. hepatocolicum**
- ▣ **lig. hepatorenale**
- ▣ **lig. gastrophrenicum**
- ▣ **lig. gastrolienale**
- ▣ **lig. gastrocolicum**
- ▣ **lig. gastropancreaticum**
- ▣ **lig. phrenicoesophageale**
- ▣ **lig. phrenicocolicum**
- ▣ **lig. phrenicorenale**
- ▣ **lig. phrenicolienale**
- ▣ **lig. pancreaticolienale**
- ▣ **lig. lienorenale**
- ▣ **lig. pyloropancreaticum**
- ▣ **lig. duodenorenale**

Recesses - pouches formed by the peritoneal folds

- duodenojejunal recess
 - superior ileocaecal recess
 - inferior ileocaecal recess
 - retrocaecal recess
 - intersigmoid recess
- 

Folds – reflection of the peritoneum arising from the abdominal wall by underlying structures

- Plica gastropancreatica
 - Plica ileocecalis
 - Plica duodenalis superior
 - Plica duodenalis inferior
 - Plica umbilicalis mediana
 - Plica umbilicalis medialis
 - Plica umbilicalis lateralis
- 

sinuses

RIGHT MESENTERIC SINUS

borders:

- medial-root of the mesentery
- Lateral – ascending colon
- Superior – transverse colon

LEFT MESENTERIC SINUS

Borders

- Medial – descending colon
 - Lateral – root of the mesentery
 - Inferior – sigmoid colon
- 

Paracolic canals

- Right paracolic canal communicates with right hepatic bursa
- Borders:
 - Medial – ascending colon
 - Lateral – parietalperitoneum
 - inferior – caecum
- Left paracolic canal communicates with lesser pelvis
- Borders:
 - Medial – descending colon
 - Lateral – parietal peritoneum
 - Superior – phrenicocolic ligament

Bursae of the abdominal cavity

▣ HEPATIC BURSA

▣ Borders:

- ▣ Superior – diaphragm
- ▣ Inferior – transverse mesocolon
- ▣ Anterior – anterior abdominal wall
- ▣ Medial – falciform ligament
- ▣ Pathology: abscess from the inferior storey of the abdominal cavity may spread here and cause subphrenic abscess through the right paracolic canal

Bursae of the abdominal cavity

- Pregastric bursa
- Borders:
 - Anterior – left lobe of the liver and anterior abdominal wall
 - Posterior – lesser omentum
- Pathology: abscess from this bursa may spread to the omental bursa

Omental bursa (bursa omentalis)

▣ **BORDERS:**

- ▣ Superior – lobus caudatus hepatis
- ▣ Inferior – mesocolon transversum
- ▣ Anterior – stomach & lesser omentum
- ▣ Posterior – parietal peritoneum
- ▣ Pathology: inflammation from this bursa may spread to the general peritoneal cavity through the epiploic foramen.

▣ **FORAMEN EPIPLOICUM**

▣ **BORDERS**

- ▣ Superior – lobus caudatus hepatis
- ▣ Inferior – superior part of duodenum
- ▣ Anterior – lig.hepatoduodenale
- ▣ Posterior – lig.hepatorenale, parietal peritoneum which covers v.cava inferior



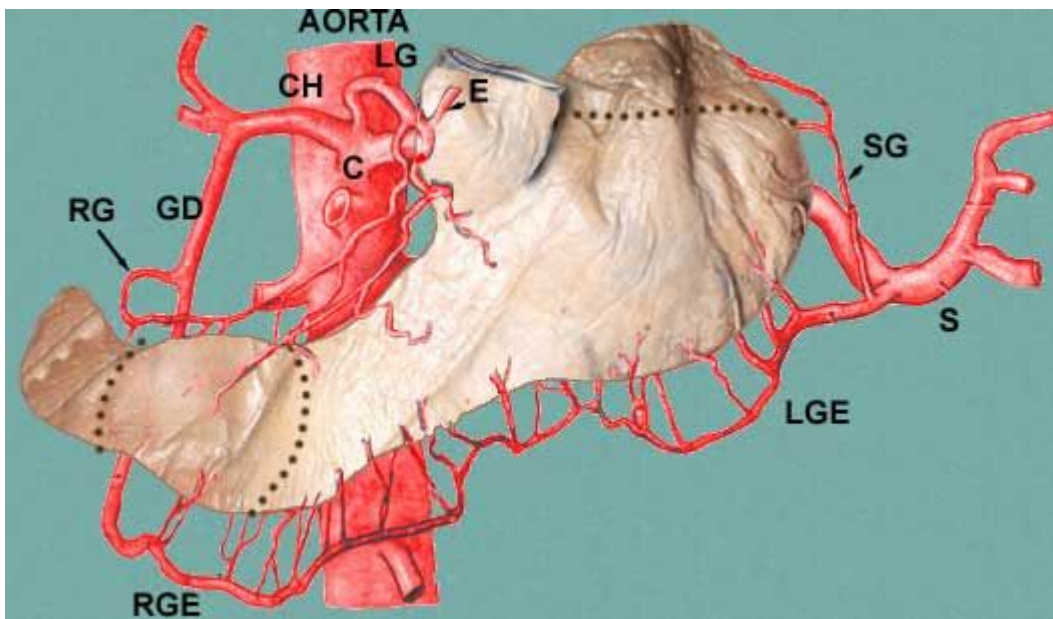

stomach

- The branches to the stomach arise from the above: celiac (C)
 - left gastric (LG) - supplies the lesser curvature of the stomach and lower esophagus
 - esophageal (E)
- splenic (S) which gives rise to:
 - short gastric (SG) - supplies area of the fundus
 - left gastroepiploic (LGE) - supplies the left part of greater curvature of the stomach
- common hepatic (CH)
 - gastroduodenal (GD)
 - right gastric (RG) - supplies right side of lesser curvature of the stomach
 - right gastroepiploic (RGE) - supplies the right part of the greater curvature of the stomach

Venous drainage from stomach

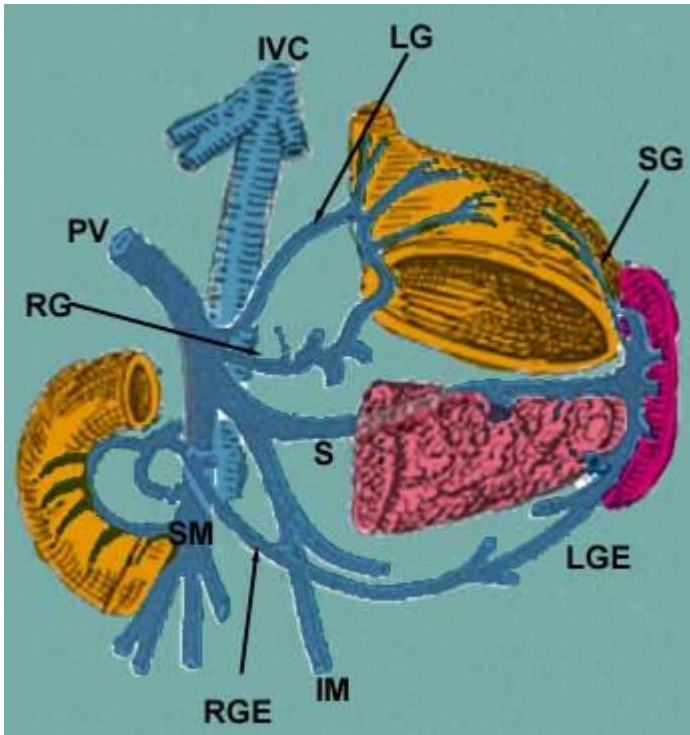

- The stomach drains either directly or indirectly into the portal vein as follows: short gastric veins (SG) from the fundus to the splenic vein (S)
- left gastroepiploic (LGE) along greater curvature to superior mesenteric vein (SM)
- right gastroepiploic (RGE) from the right end of greater curvature to superior mesenteric vein (SM)
- left gastric vein (LG) from the lesser curvature of the stomach to the portal vein (PV)
- right gastric vein (RG) from the lesser curvature of the stomach to the portal vein (PV)

Nerve supply



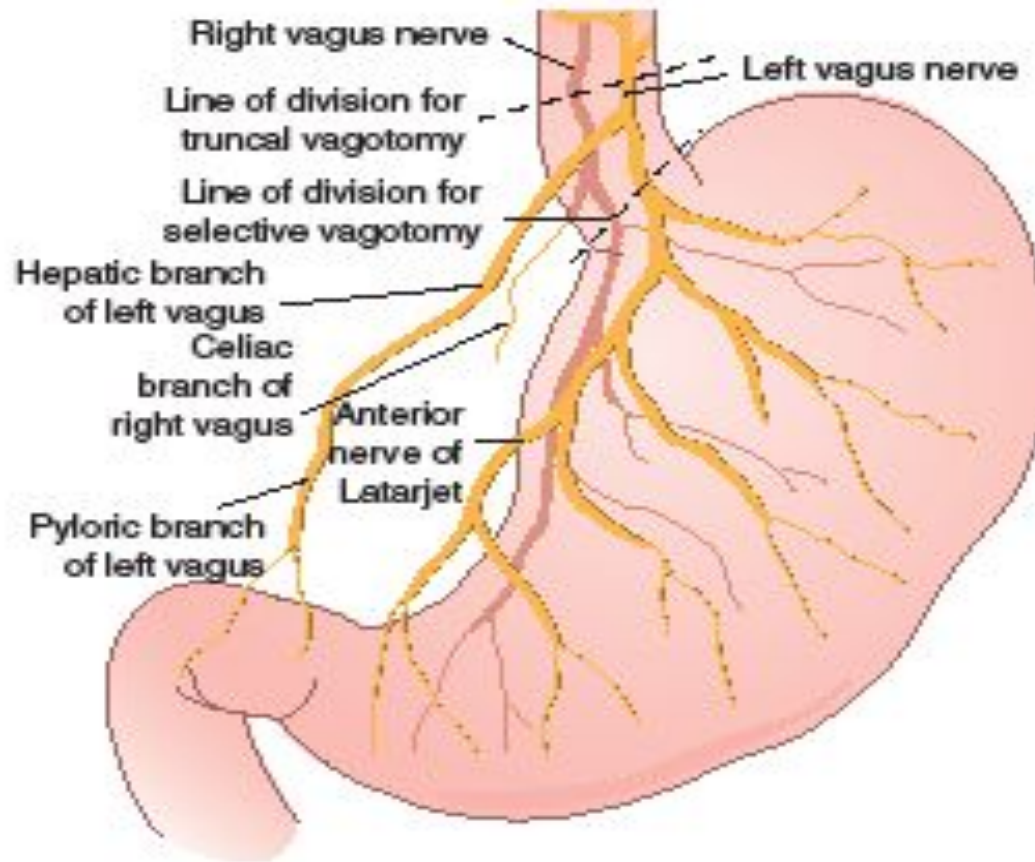

Copyright © 2004, Elsevier.

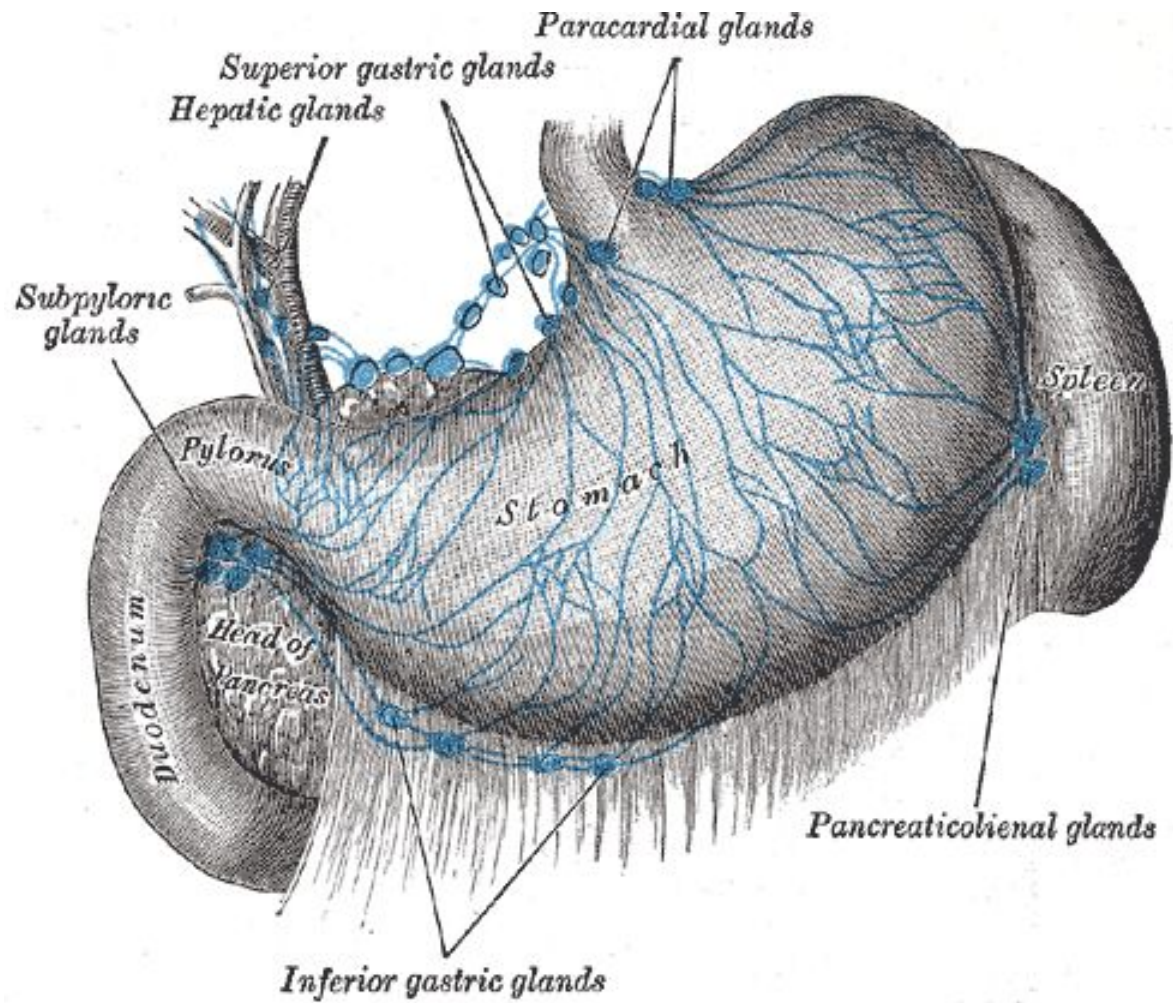

Gastritis (acute or stress)



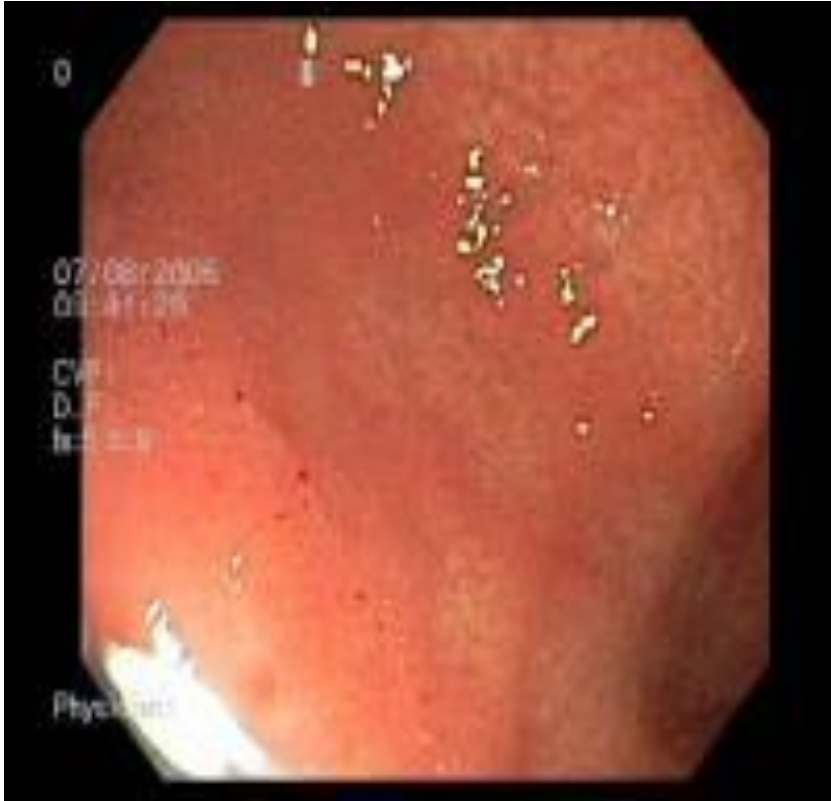

- Produces inflammation of the mucosa.
- Can be associated with erosions and bleeding.
- Causes:
 - *H. pylori*, NSAIDS, bile reflux, Etoh, radiation, local trauma, physiologic stress.

Menetrier's Disease (aka Hypertrophic Gastritis)



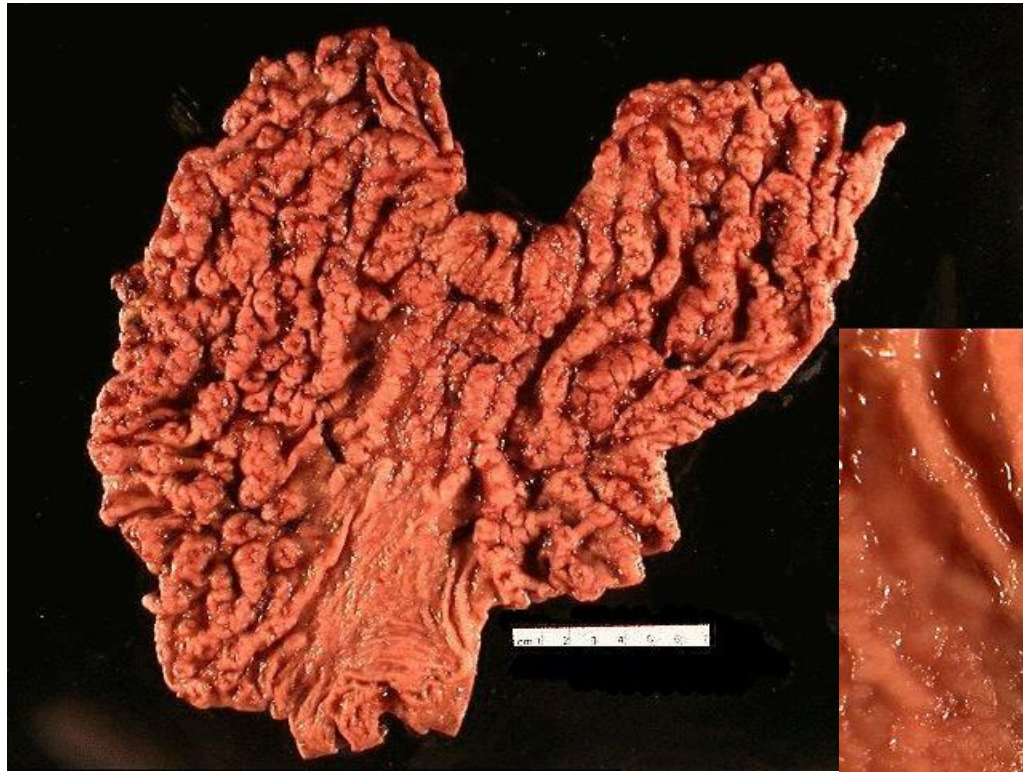

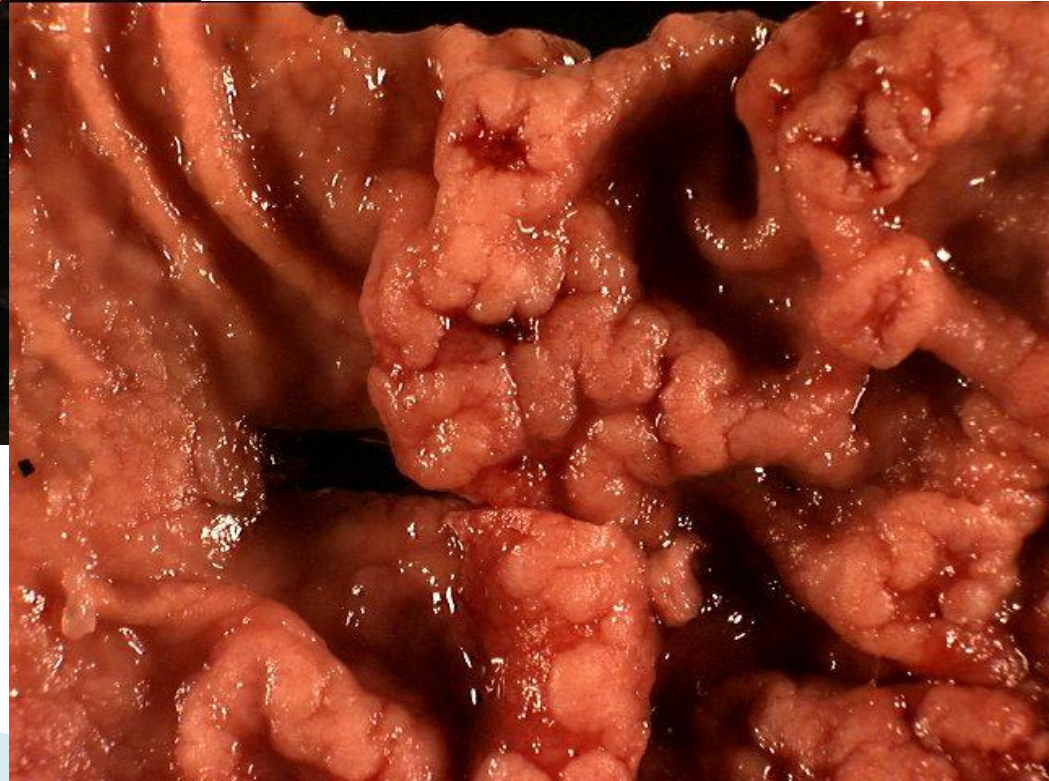

Gastric Polyps



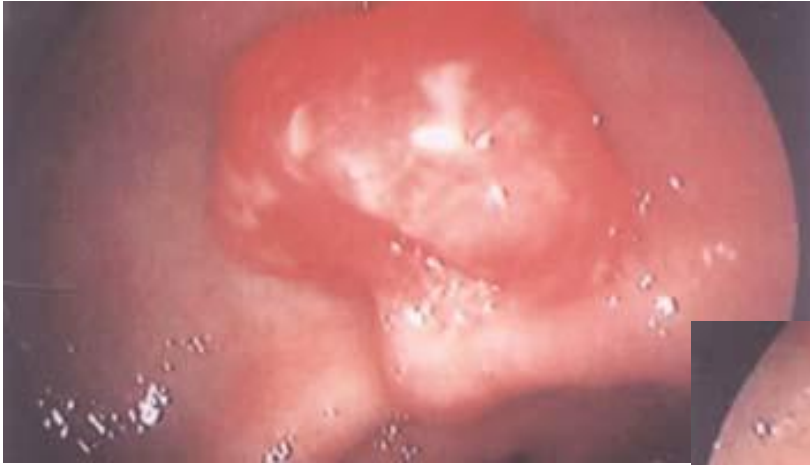

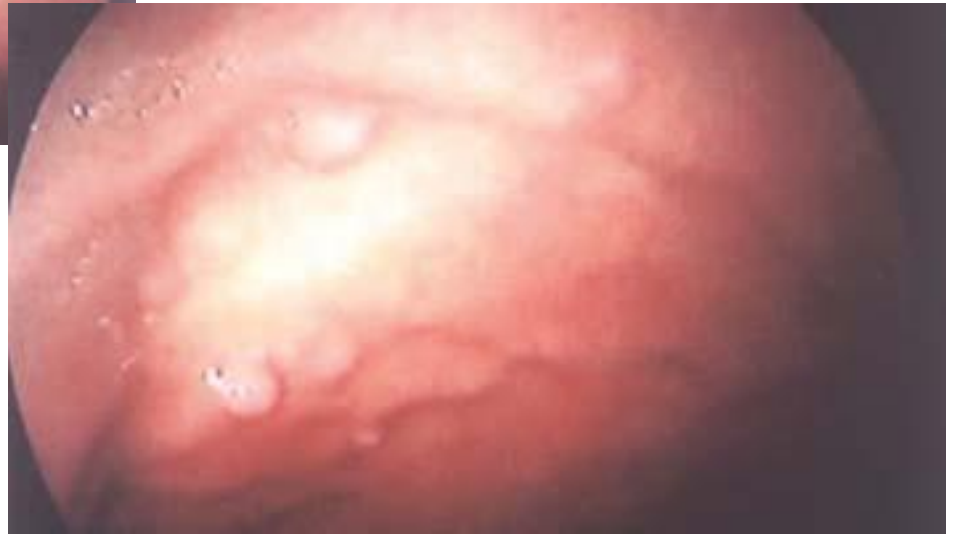

Bezoars

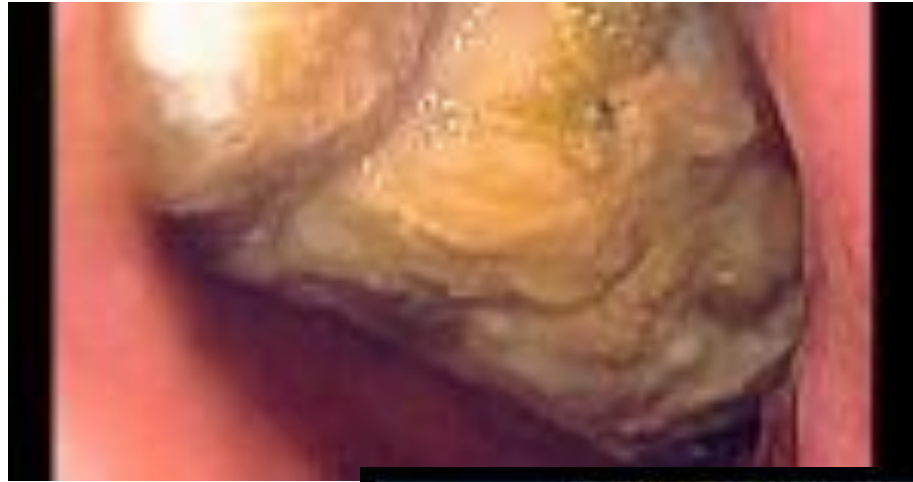

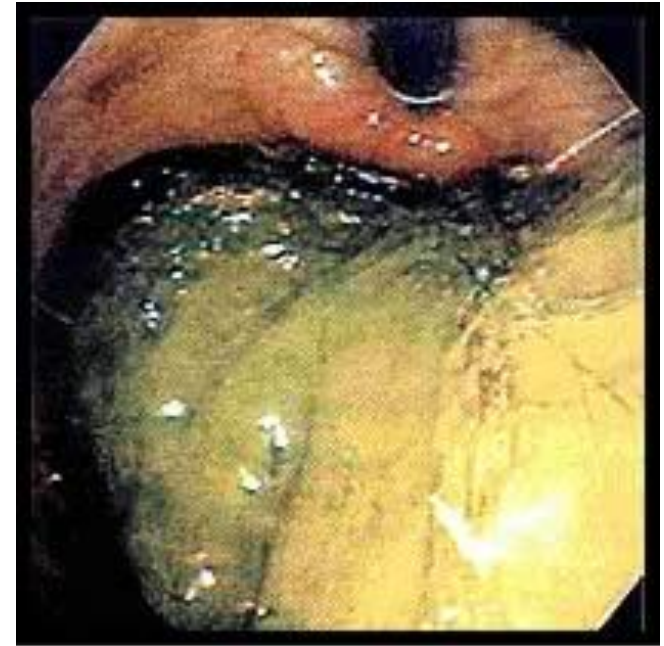

Image 5



Image 4

The “Culprit”

- H. pylori
- Treatment:
 - Triple therapy



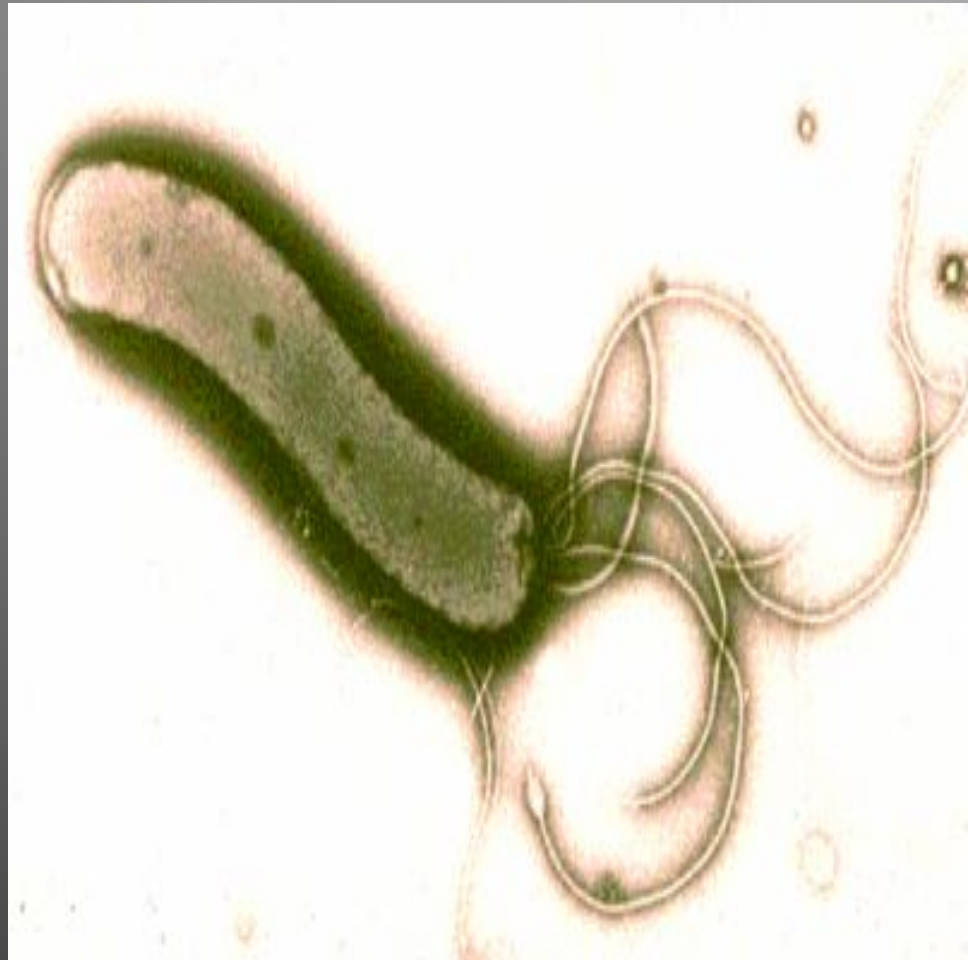

Gastric ulcers



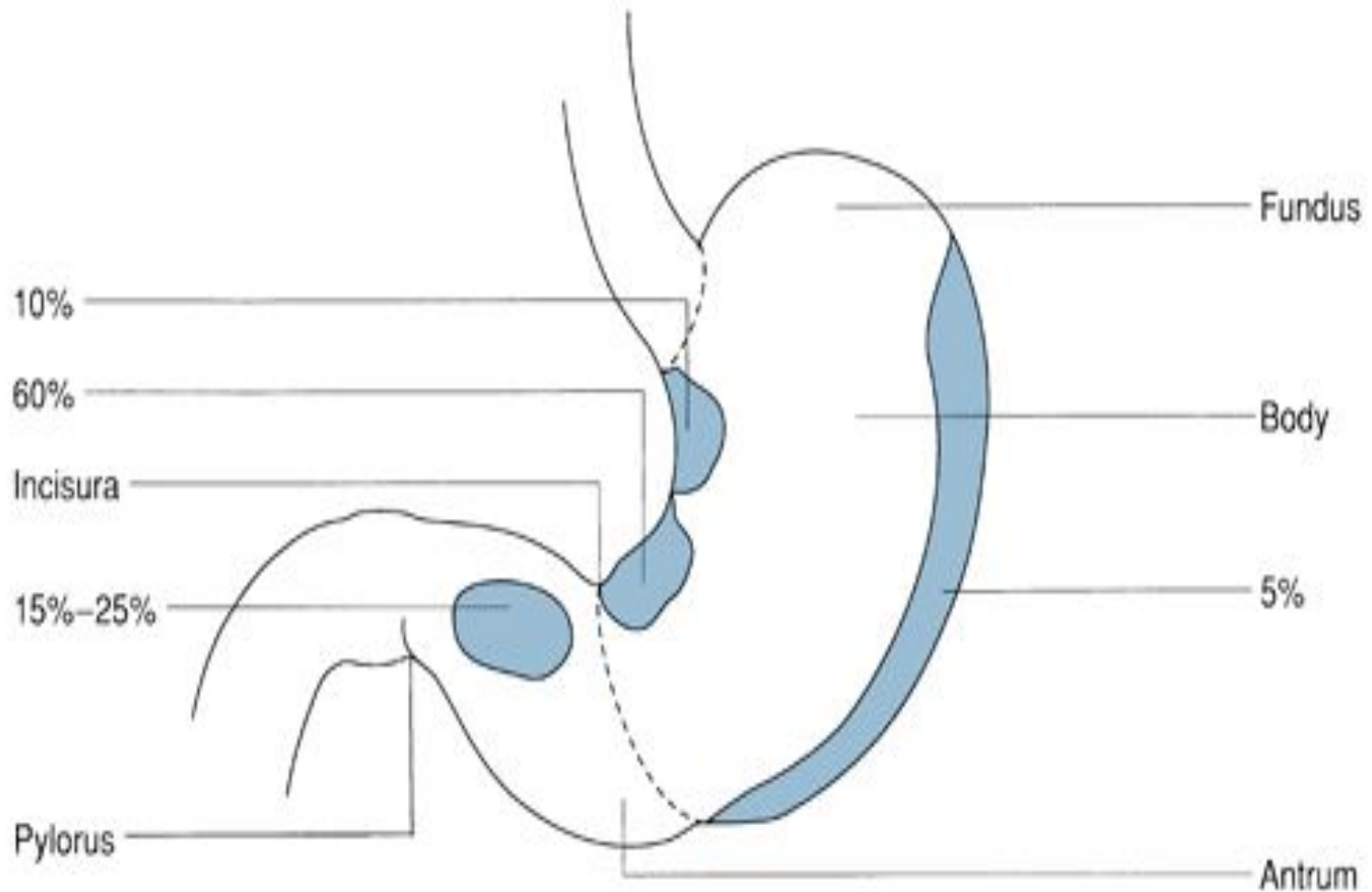

Gastric Ulcers



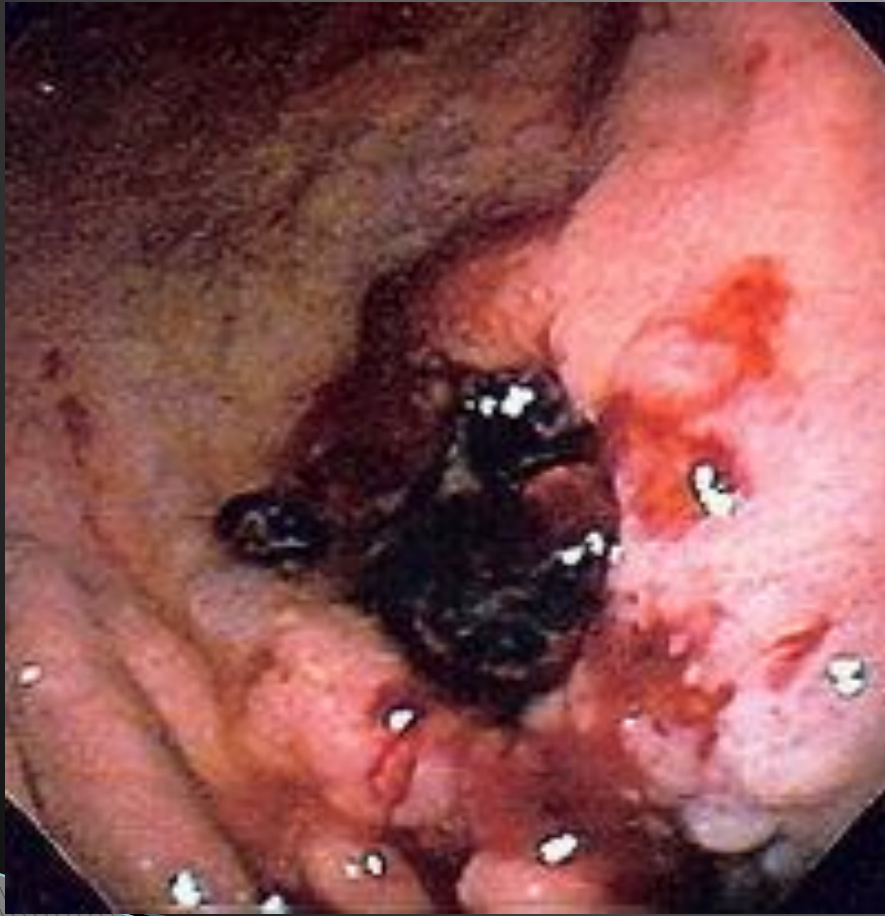

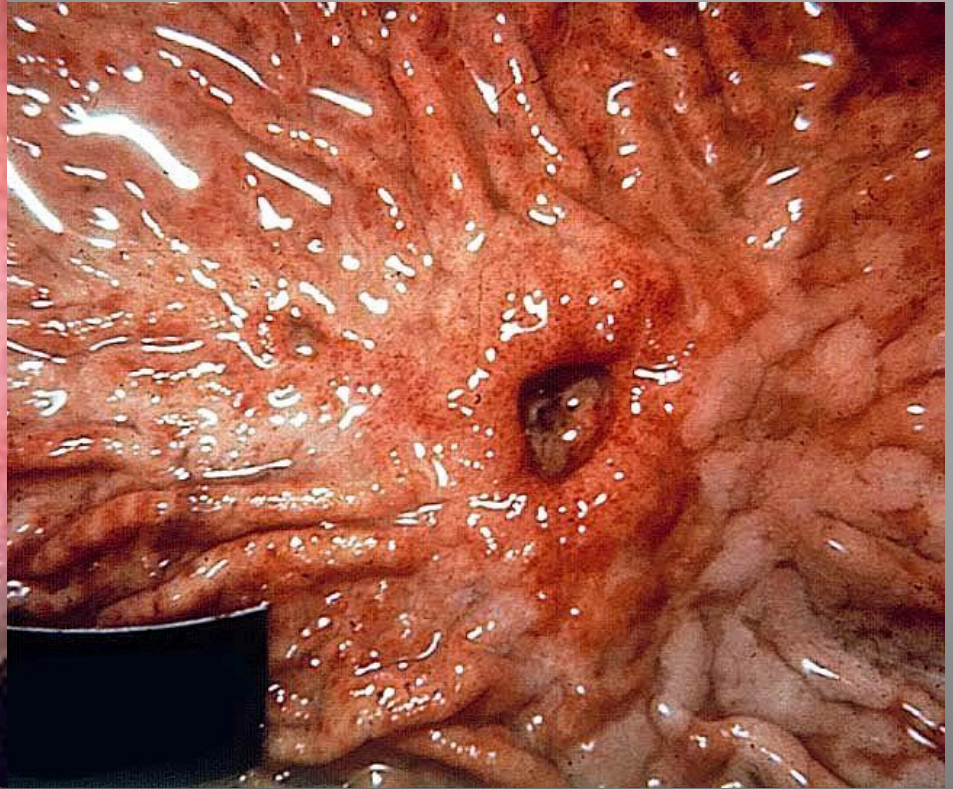

History of Peptic Ulcer Surgery

- Harberer 1882- first gastric resection for ulcer
 - Billroth 1885- Billroth II gastrectomy
 - Hofmeister 1896- Retrocolic anastomosis
 - Dragstedt 1943- Truncal vagotomy
 - Visick 1948- vagotomy and drainage
 - Johnson 1970- highly selective vagotomy
- 

Laser Coagulation of Bleeding Ulcer



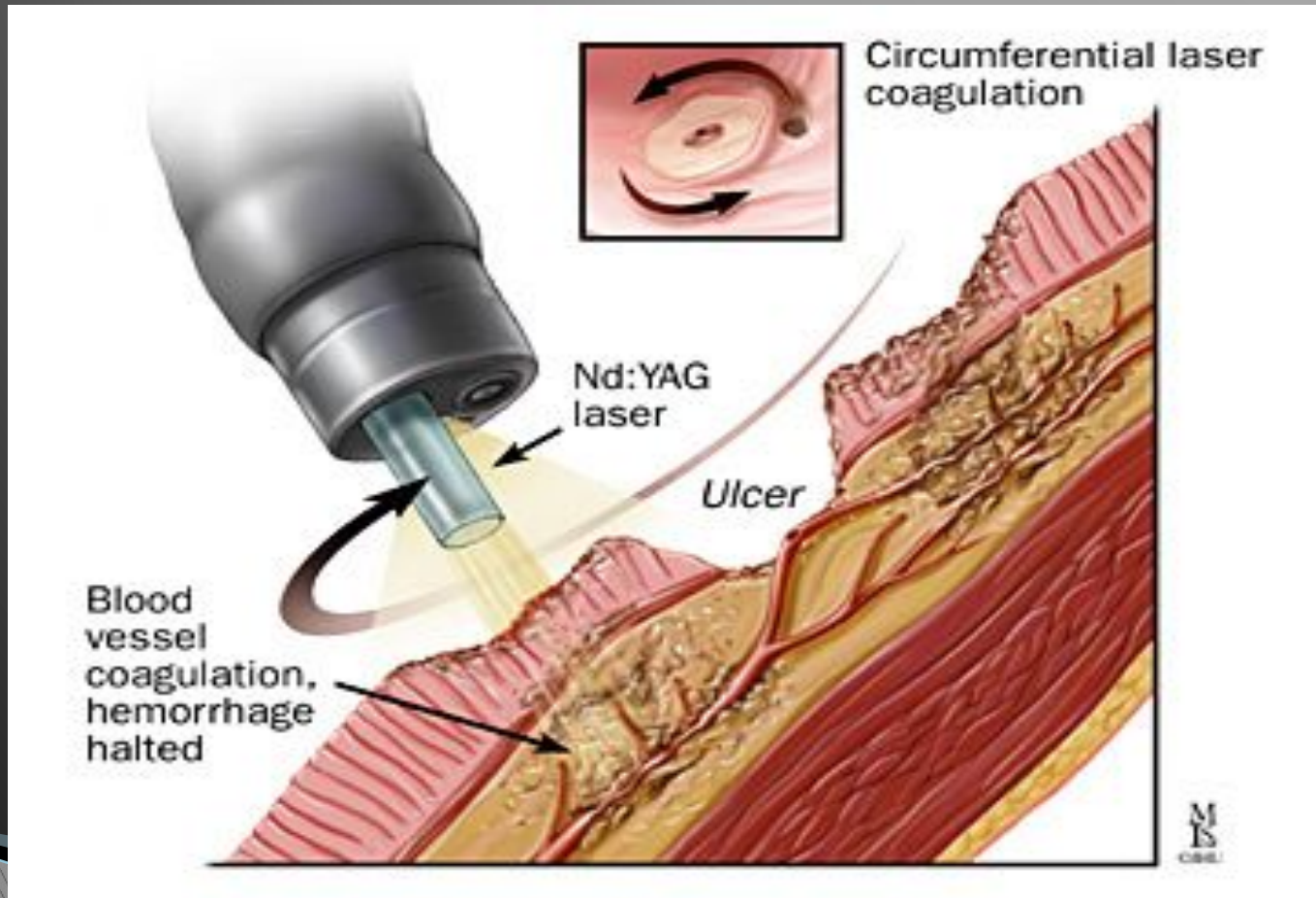

Coil Embolization of Bleeding Ulcer



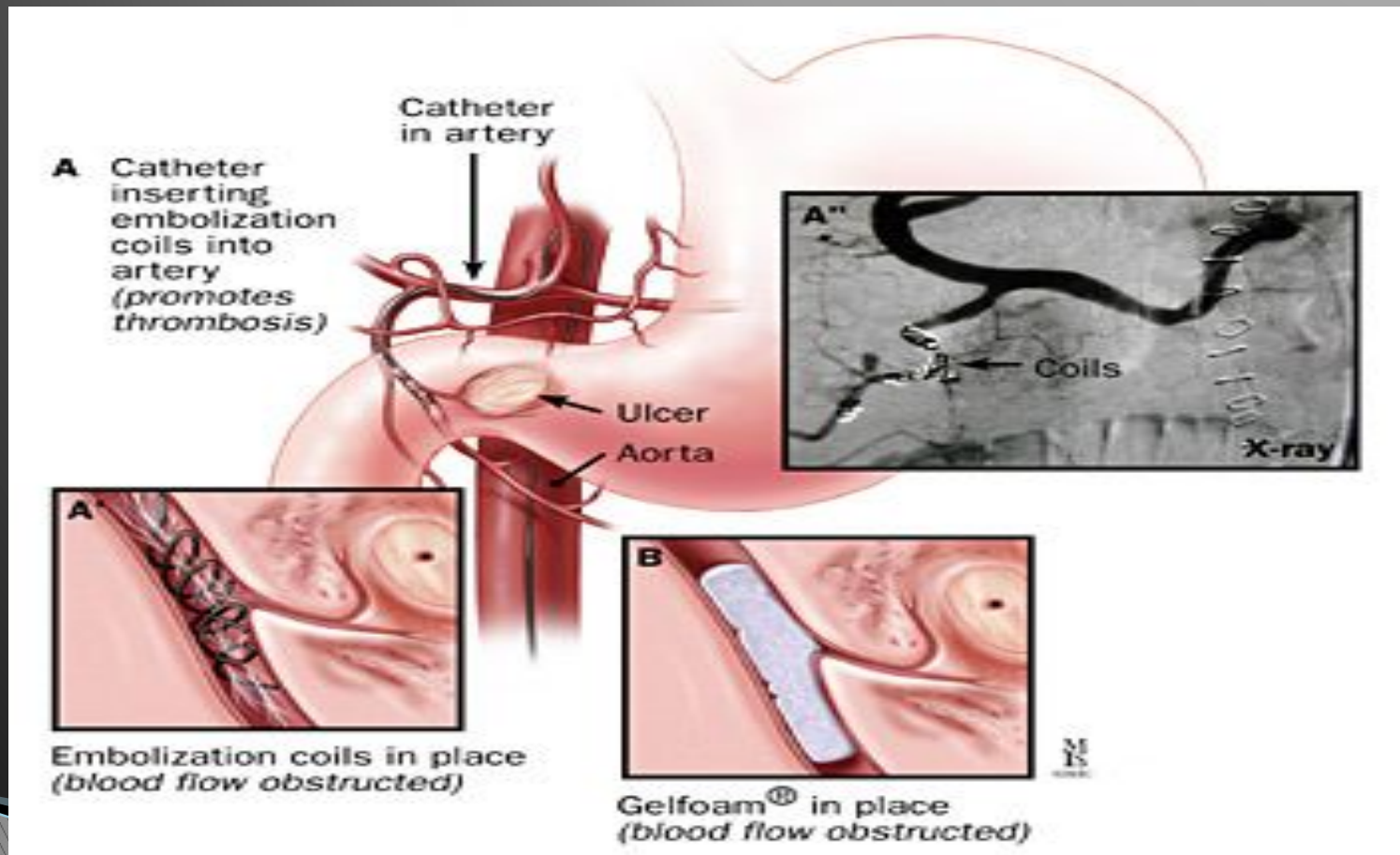

Pyloroplasty for Bleeding Ulcer



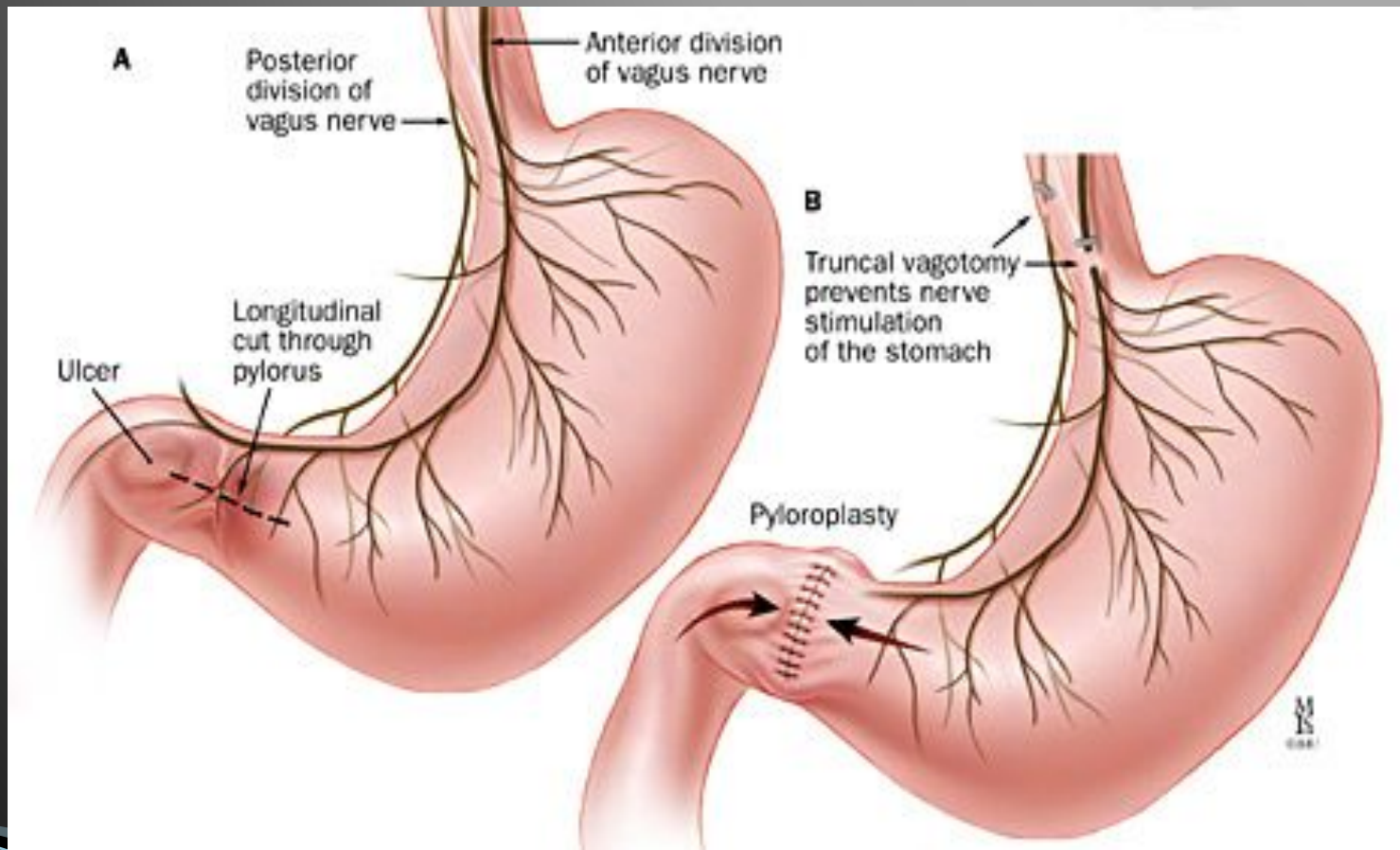

Open Surgical Procedures

- ▣ Truncal vagotomy and pyloroplasty
 - ▣ Truncal vagotomy and gastrojejunostomy
 - ▣ Truncal vagotomy and antrectomy
 - ▣ Highly selective vagotomy
- 

Operations on stomach

▣ **GASTROSTOMY**

▣ **Temporary gastrostomy**

- ▣ Minimal gastrostomy
- ▣ Vitzel's gastrostomy
- ▣ Stamm-Kader's gastrostomy

▣ **Permanent gastrostomy**

- ▣ Toprover's gastrostomy
- ▣ Beck Jian's gastrostomy

▣ **PARTIAL RESECTION OF THE STOMACH**

- ▣ **Billroth I** – the stump of the stomach is anastomosed with that of the duodenum

- ▣ **Billroth II** - the stump of the stomach is anastomosed with the initial portion of the ileum

▣ **Modifications of Billroth II**



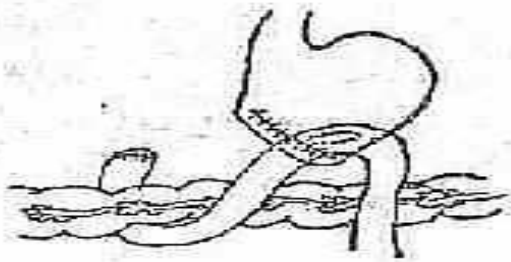

Billroth II



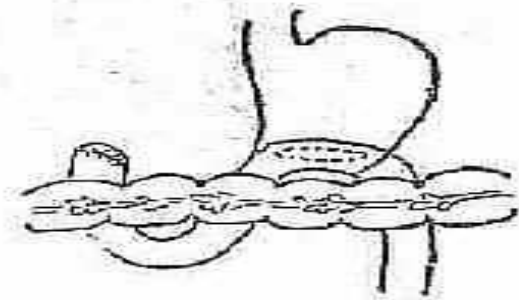

Polya



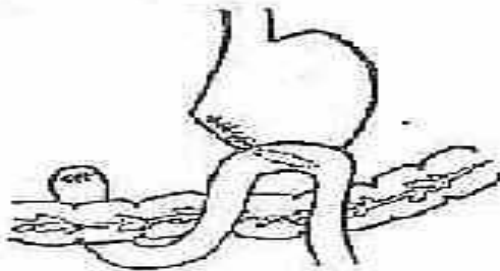

Von-Eisselberg



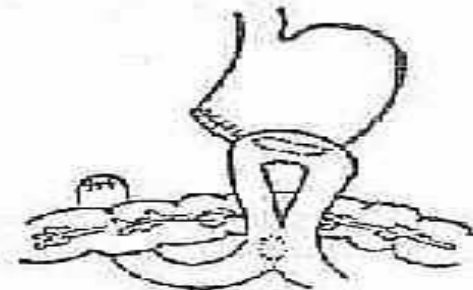

Braun-Jacobsteyn

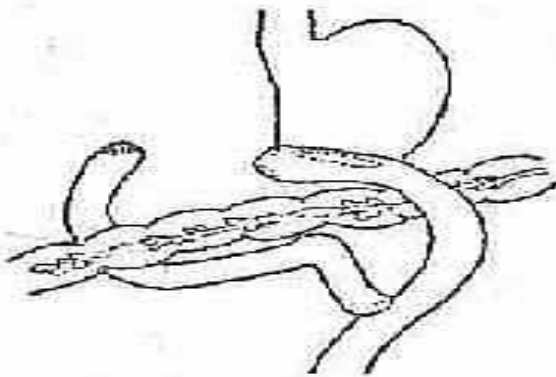

Roux

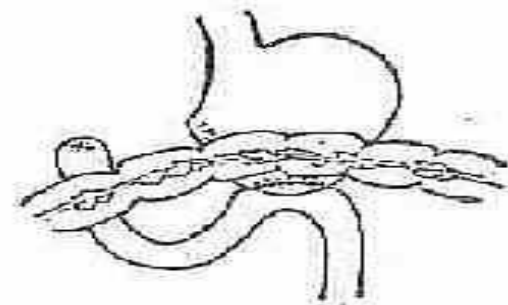

Hofmeister-Finsterlin

Roux -en -Y Reconstruction



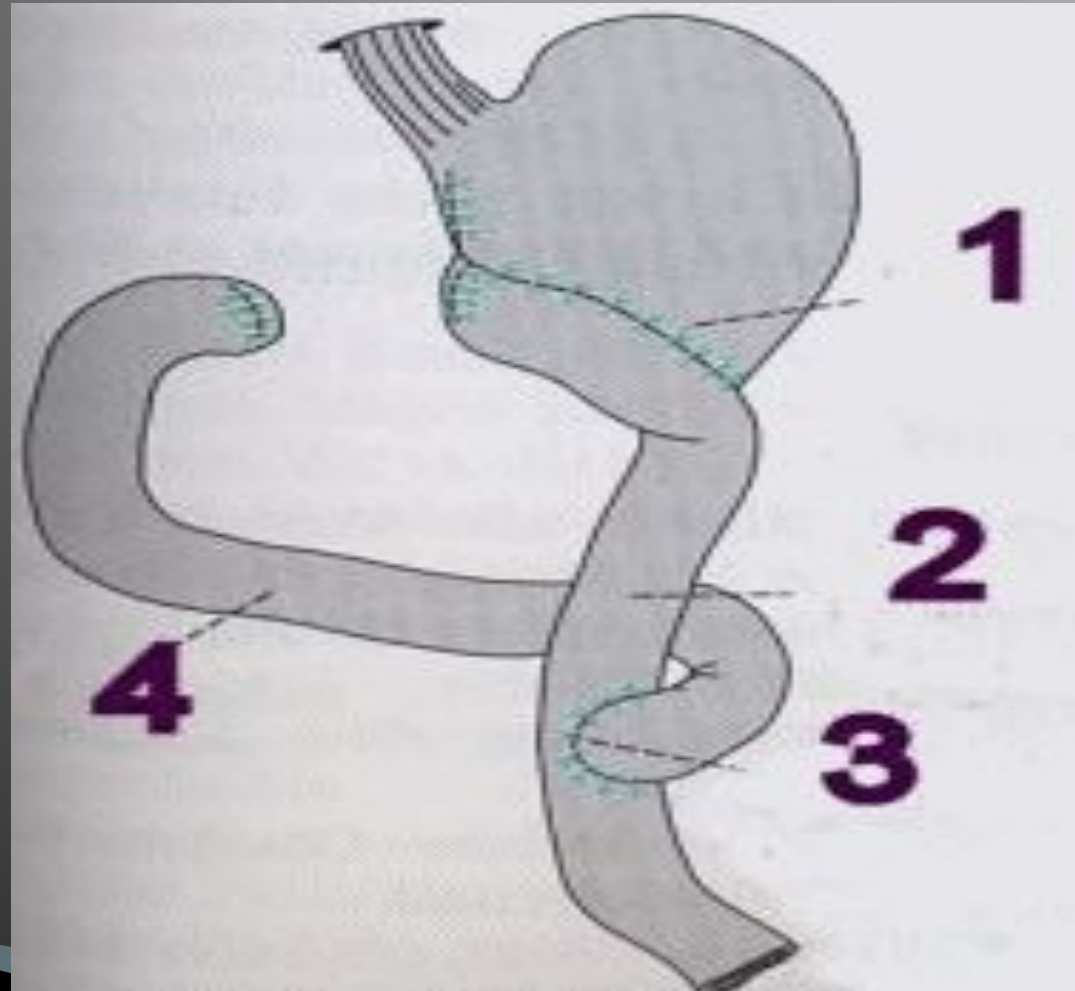

Antecolic and Retrocolic BII



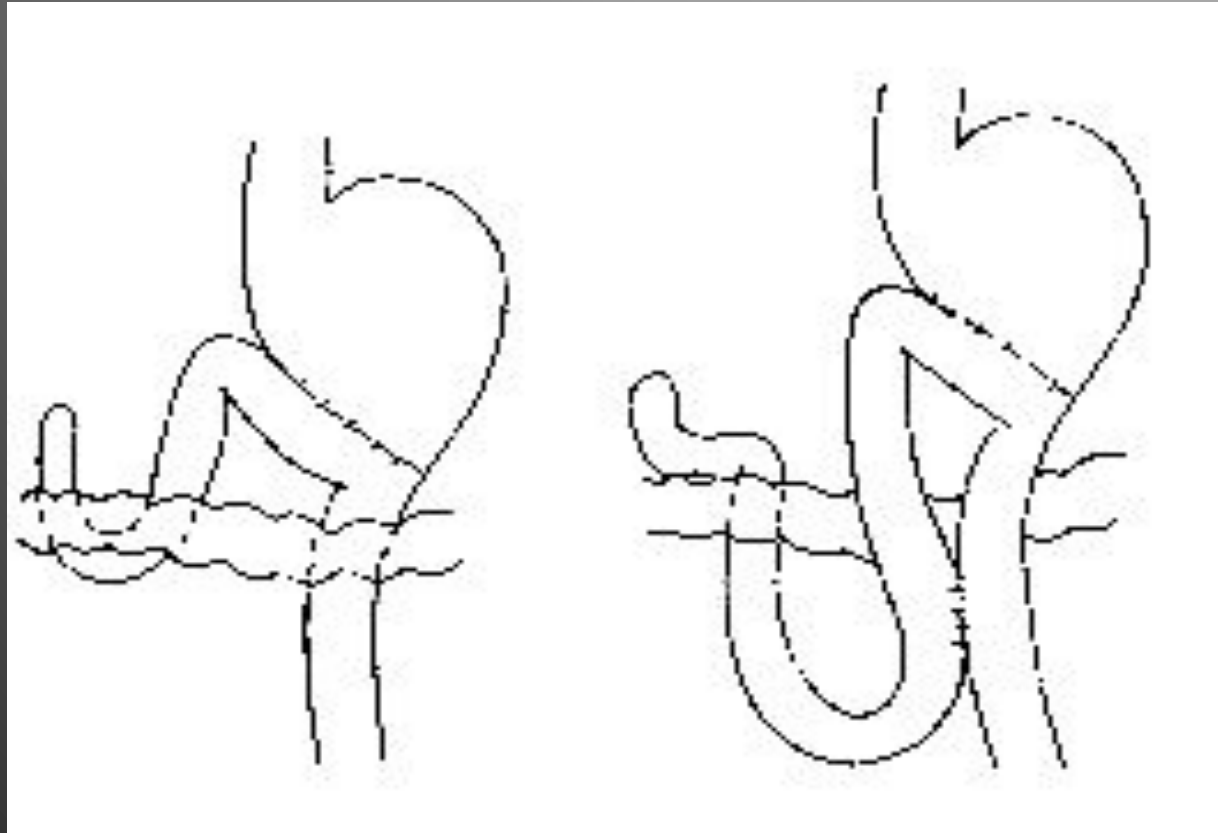

Truncal Vagotomy

- Resect 1-2cm of each vagal trunk on distal esophagus.
 - Reduces acid by 80%.
 - Denervates parietal cells, antral pump, pyloric sphincter mechanism.
 - Delays gastric emptying, so need drainage.
 - With pyloroplasty recurrence 3-10%
 - With pyloroplasty morbidity 1-2%
- 

Antrectomy and Truncal Vagotomy with BI



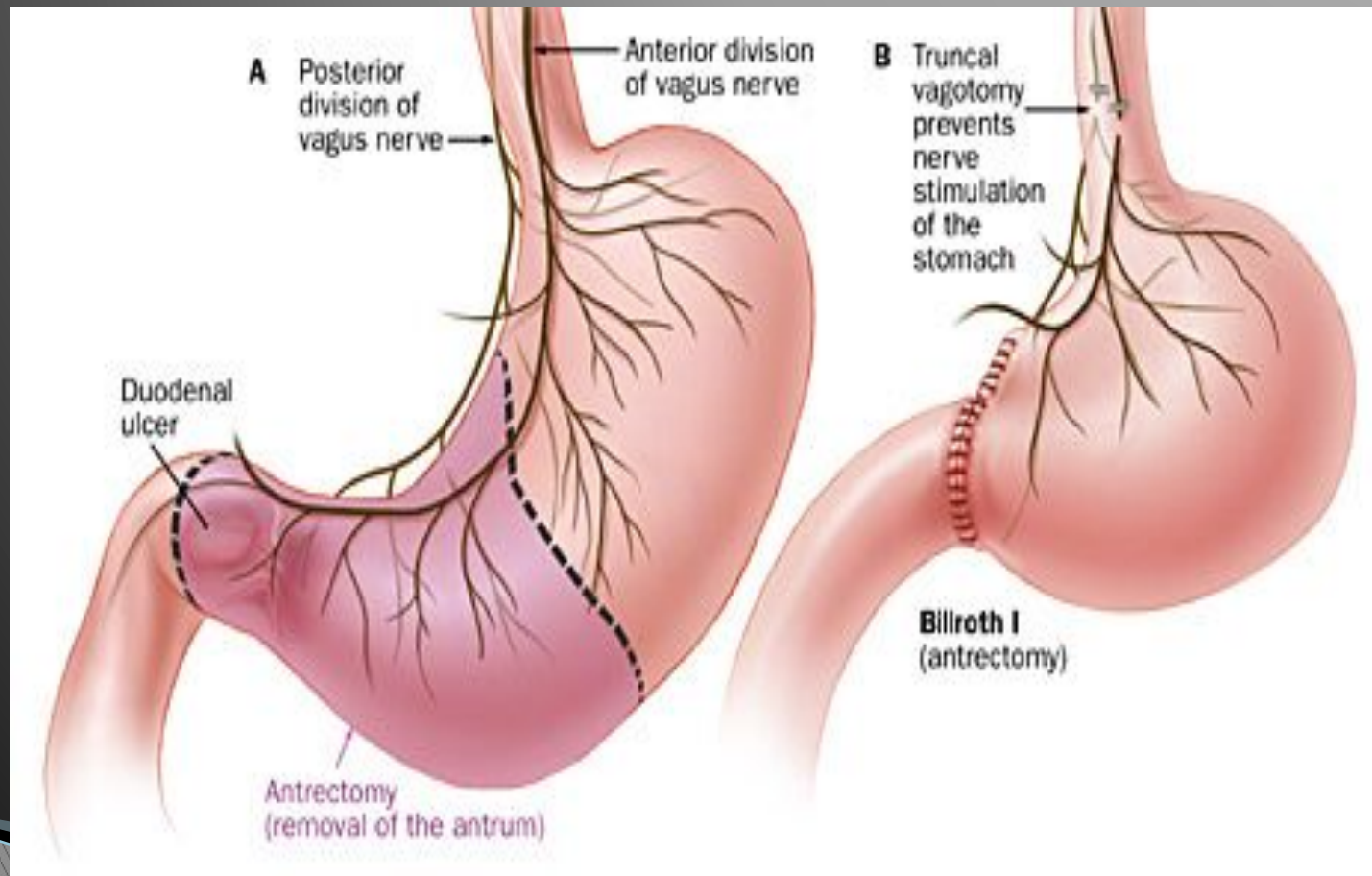

Truncal Vagotomy and Antrectomy

- ❑ Entails distal gastrectomy of 50-60% of stomach.
 - ❑ Removes parietal cell mass.
 - ❑ Requires a BI or BII reconstruction.
 - ❑ Recurrence rate 0.6-4%
 - ❑ Morbidity rate 0.9-1.6%
- 

Selective Vagotomy

- Total denervation of the stomach from diaphragmatic crus to pylorus.
- Procedure still needs drainage, but advantage is other organs are spared, liver, gallbladder, small bowel, colon.

Highly Selective Vagotomy

- Spares nerves of Latarjet, but divides vagal branches to proximal 2/3 of stomach.
 - Antral innervation is thus preserved, gastric emptying preserved, so drainage procedure unnecessary.
 - Recurrence rate 10-15%
 - Lowest morbidity of all
- 

Types of Vagotomies

TYPES OF VAGOTOMY



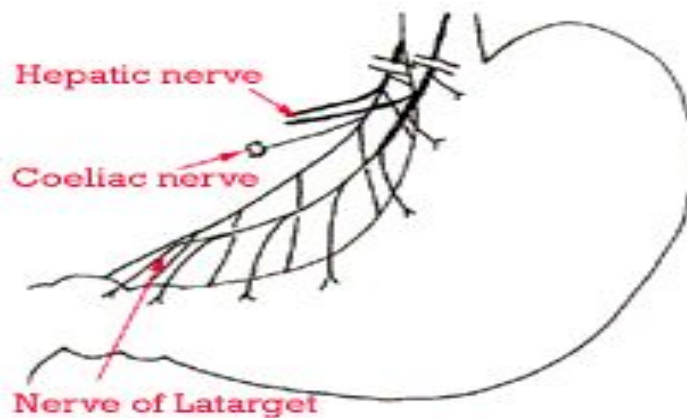

Truncal

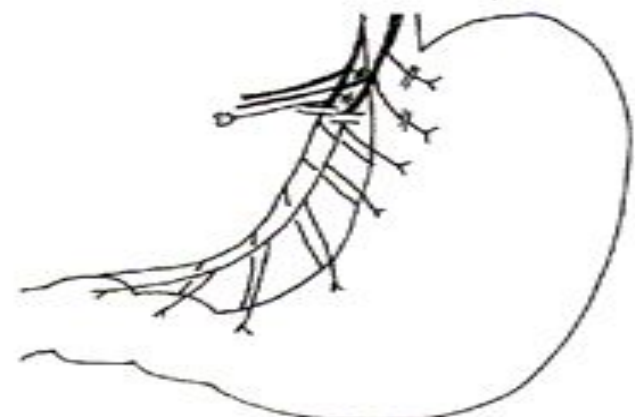

Selective

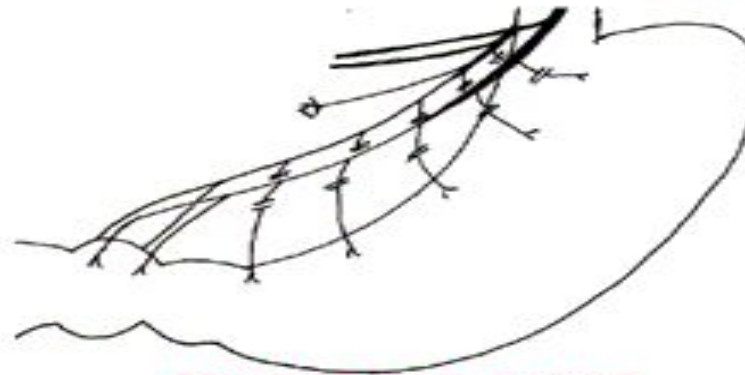

Highly selective

Gastric Adenocarcinoma



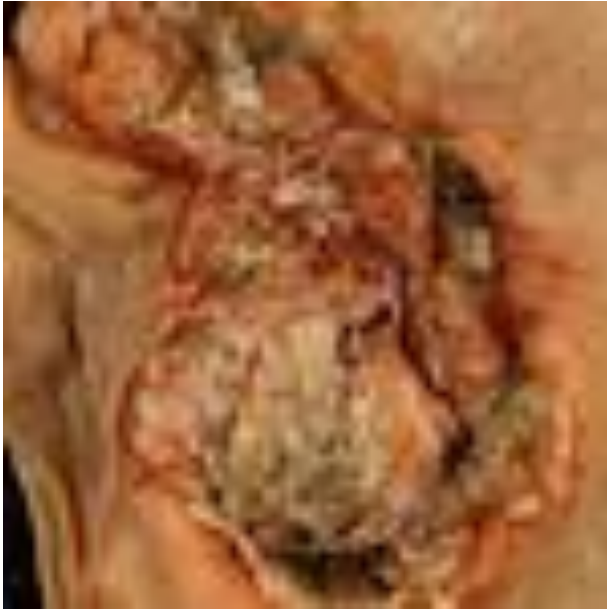

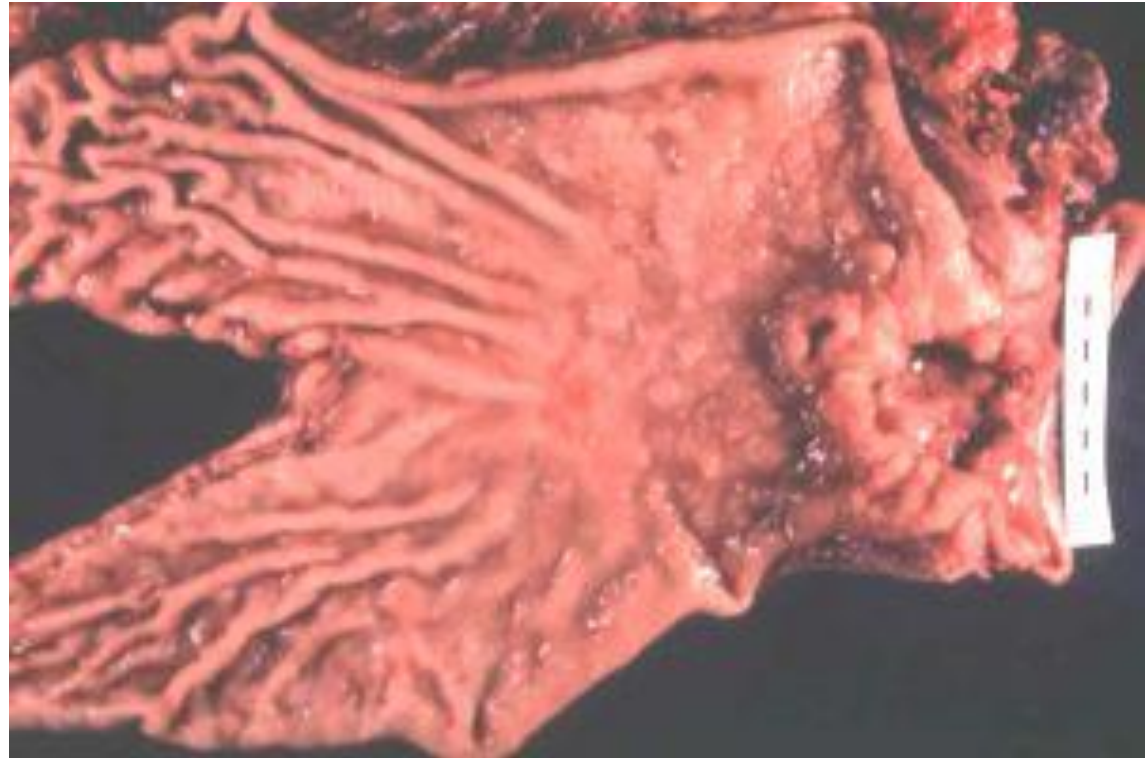

Duodenum



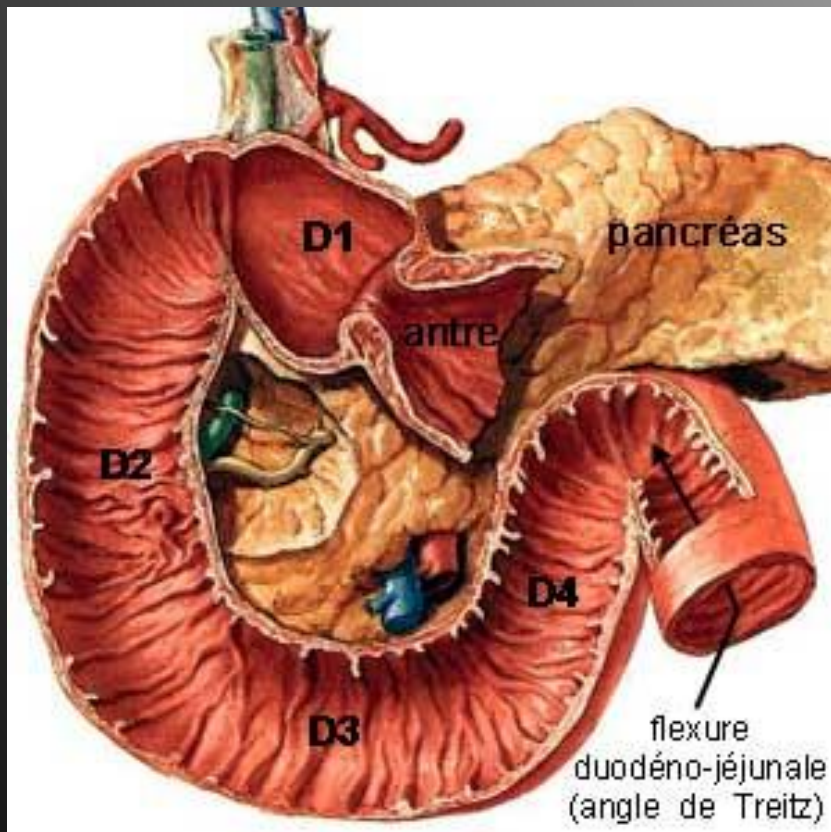

- 4 parts
- Metabolically active
 - Produces many enzymes
- D2: site of pacemaker
- D2: posterolateral insertion of ampulla.
- Becomes jejunum at the _____?

Duodenum

- Brunner's glands
- Blood supply:
 - GDA- superior pancreaticoduodenal
 - SMA- inferior pancreaticoduodenal



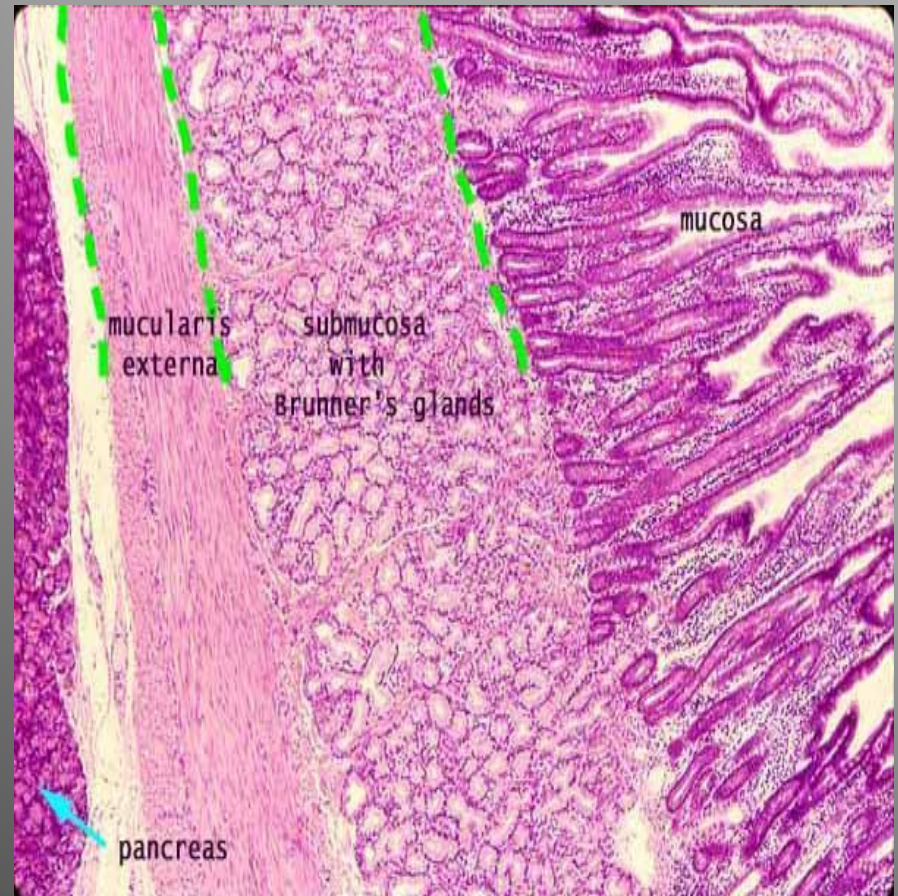

duodenum

- ❑ **Blood Supply of the Duodenum**
- ❑ superior pancreaticoduodenal
 - anterior and posterior branches
- ❑ inferior pancreaticoduodenal
 - anterior and posterior branches



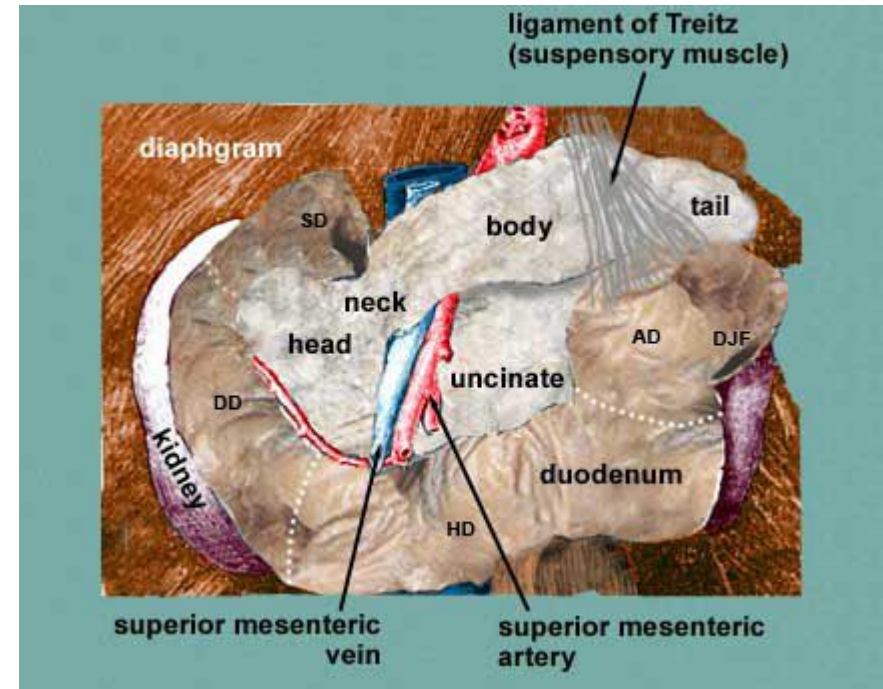

Duodenal Ulcers

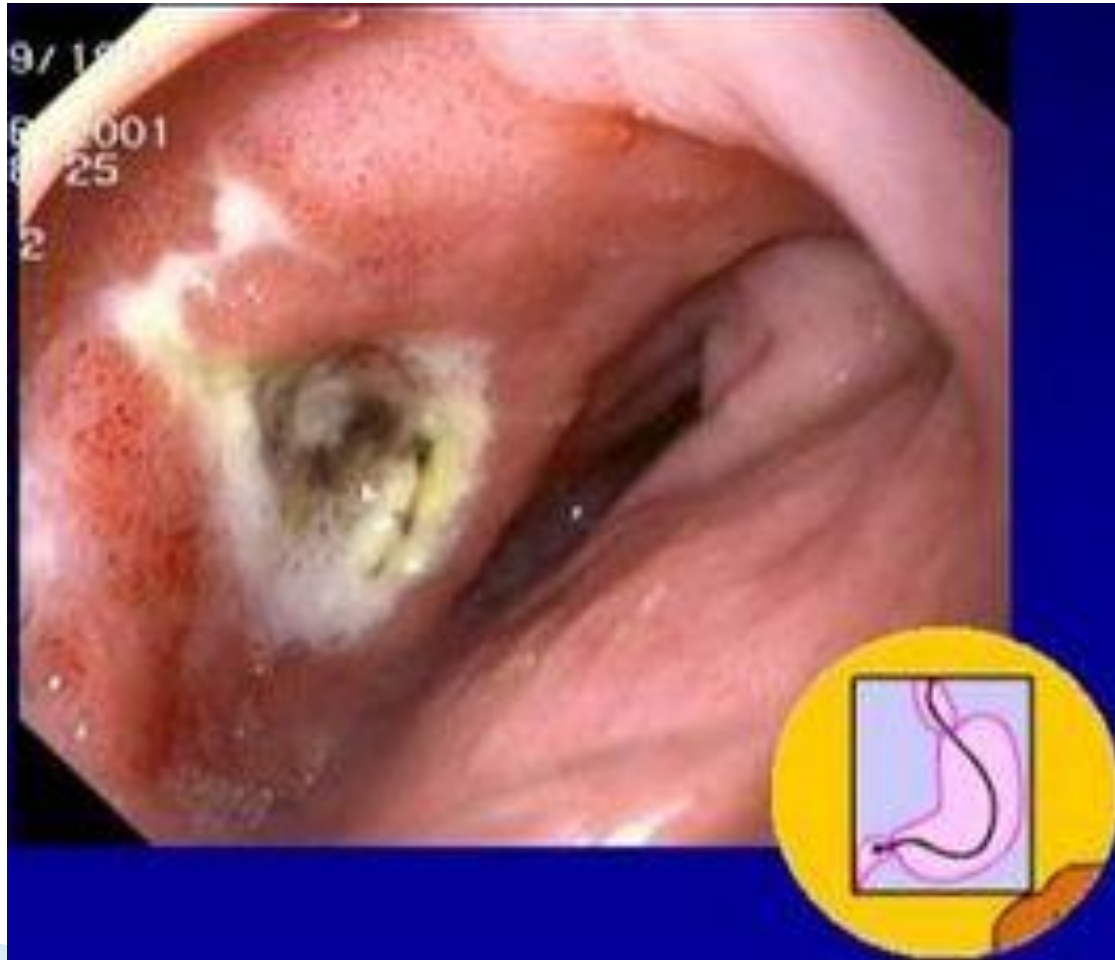

Obstruction



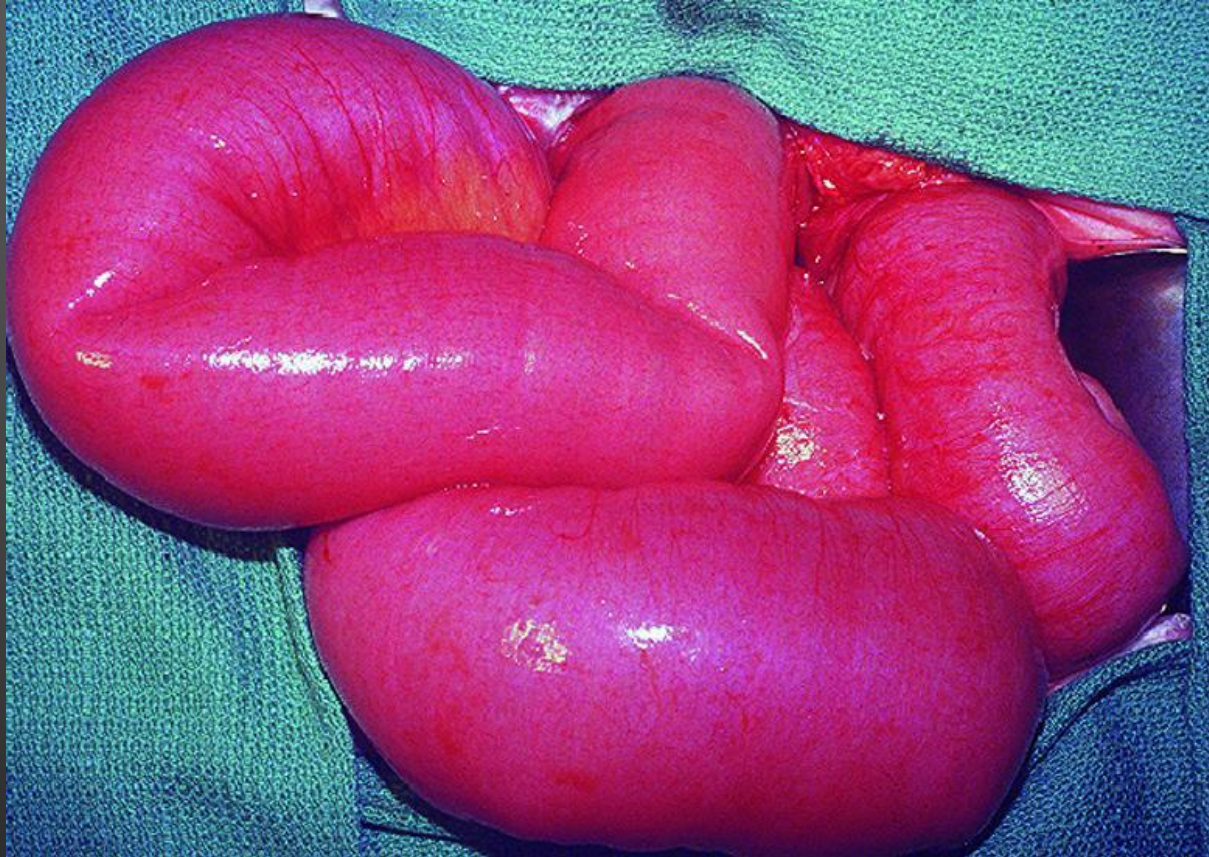

Small Bowel Obstruction

- History
 - Prior surgery
 - Hernias
- Signs and Symptoms
 - Colicky abdominal pain
 - Nausea and vomiting
 - Abdominal distension
 - Rectal exam
- No peritoneal signs



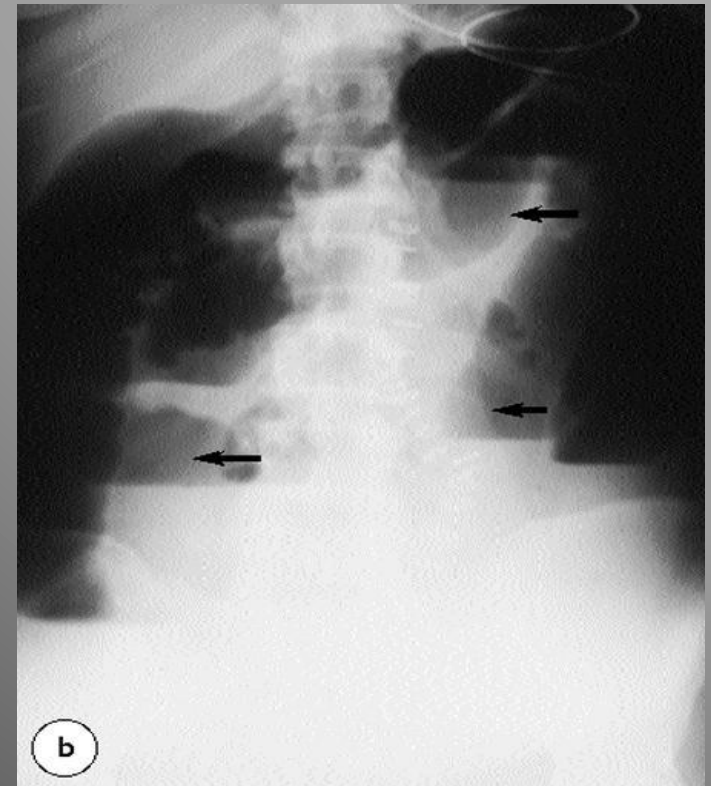

Intestinum Crasum



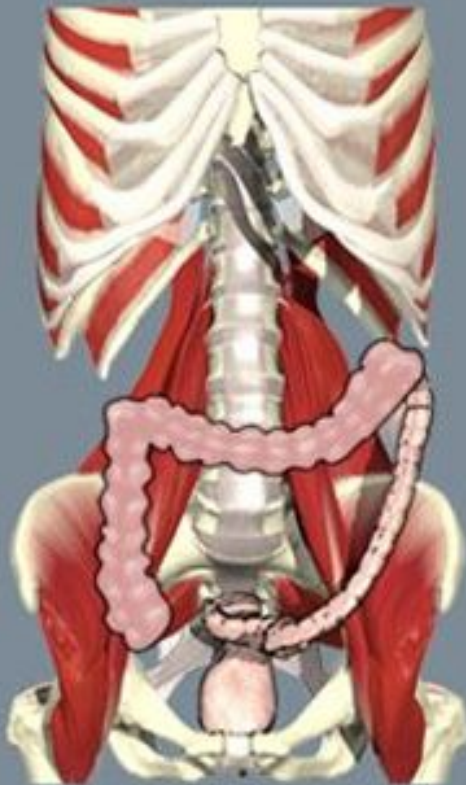

Normal position

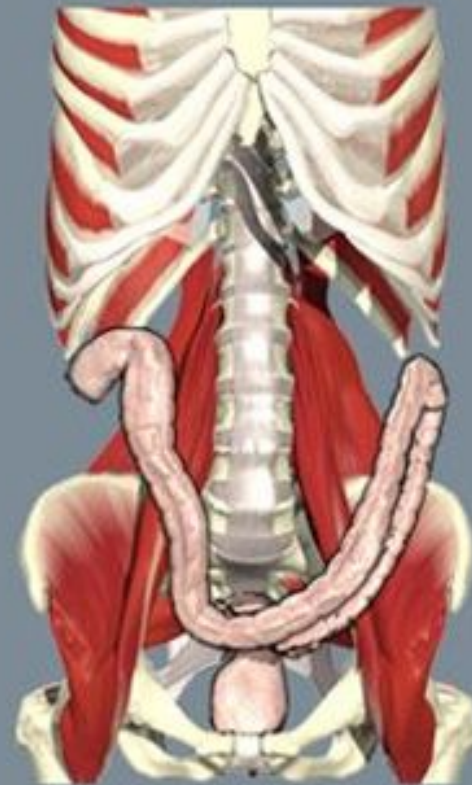

U-shaped

Large Bowel Obstruction



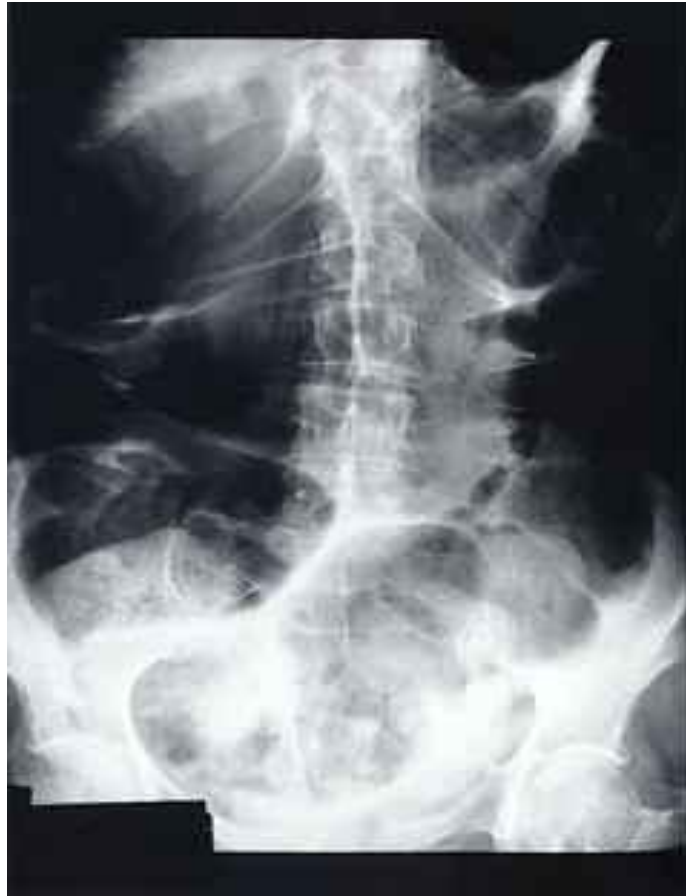

colostomy



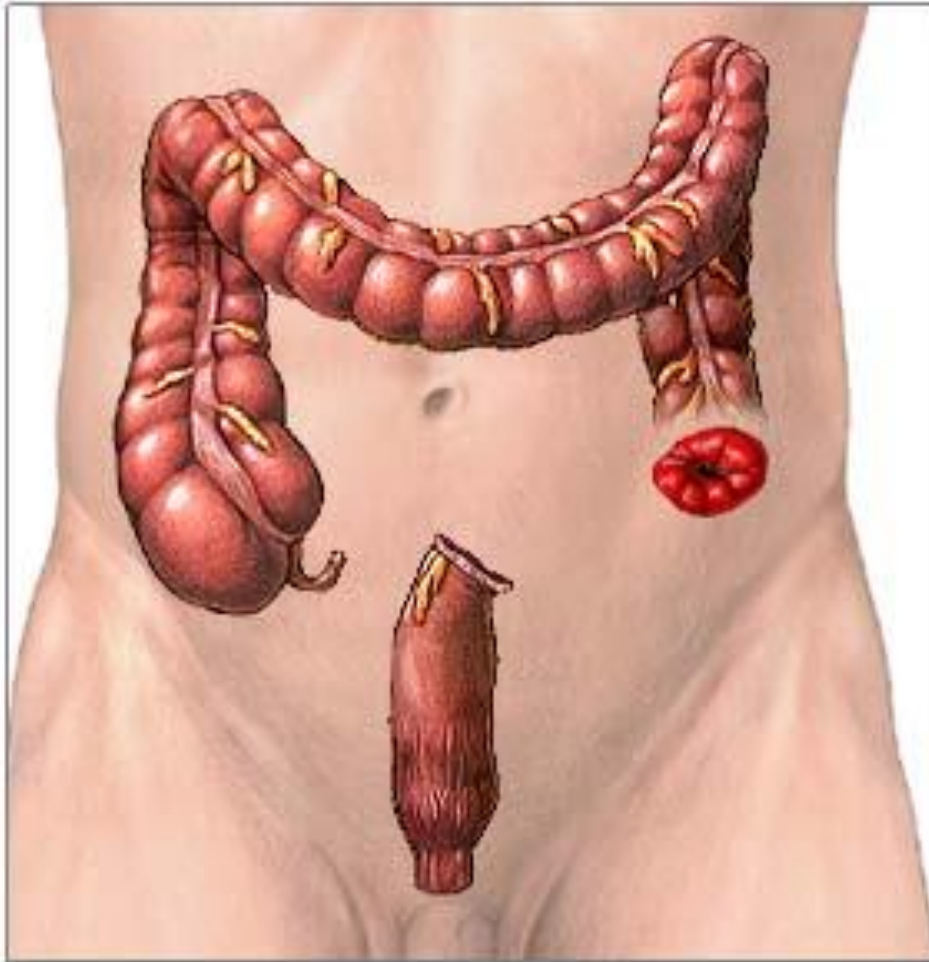

Healthy
bowel tissue
is stitched to
the abdomen
(colostomy)

Anastomosis

- Stapled vs. Hand-Sewn
 - Brundage et al. J trauma. 1999
 - Multicenter retrospective cohort design
- “anastamotic leaks and intra-abdominal abscesses appear to be more likely with stapled bowel repairs compared with sutured anastamoses in the injured patient. Caution should be exercised in deciding to staple a bowel anastomosis in the trauma patient.”

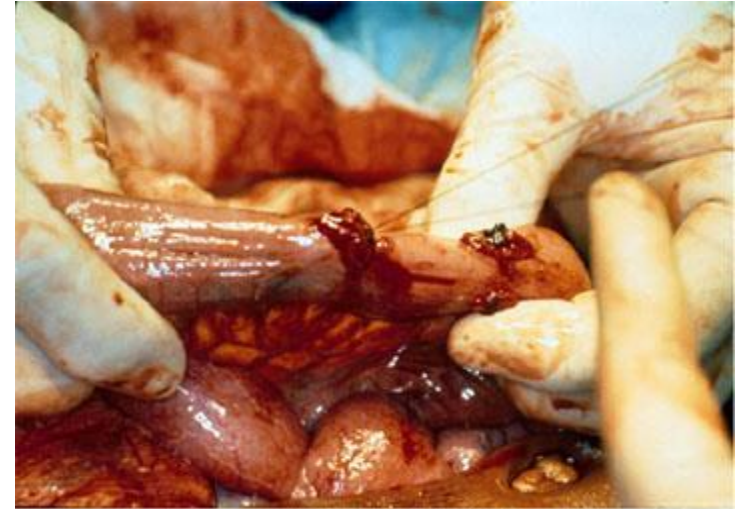

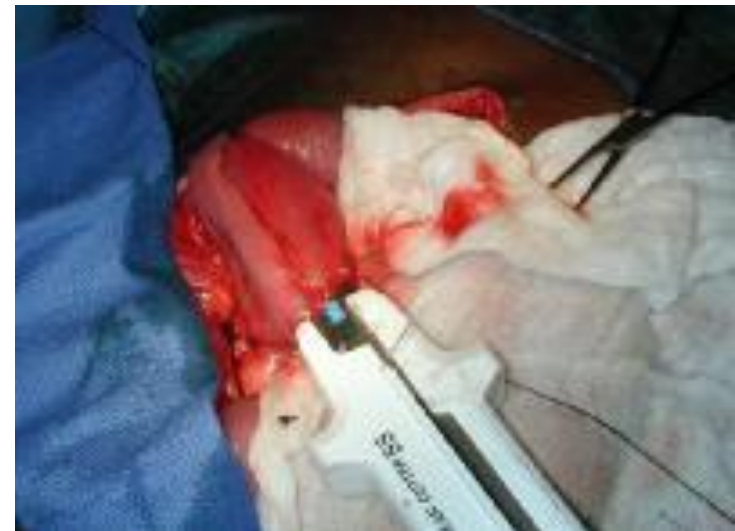

Anastomosis

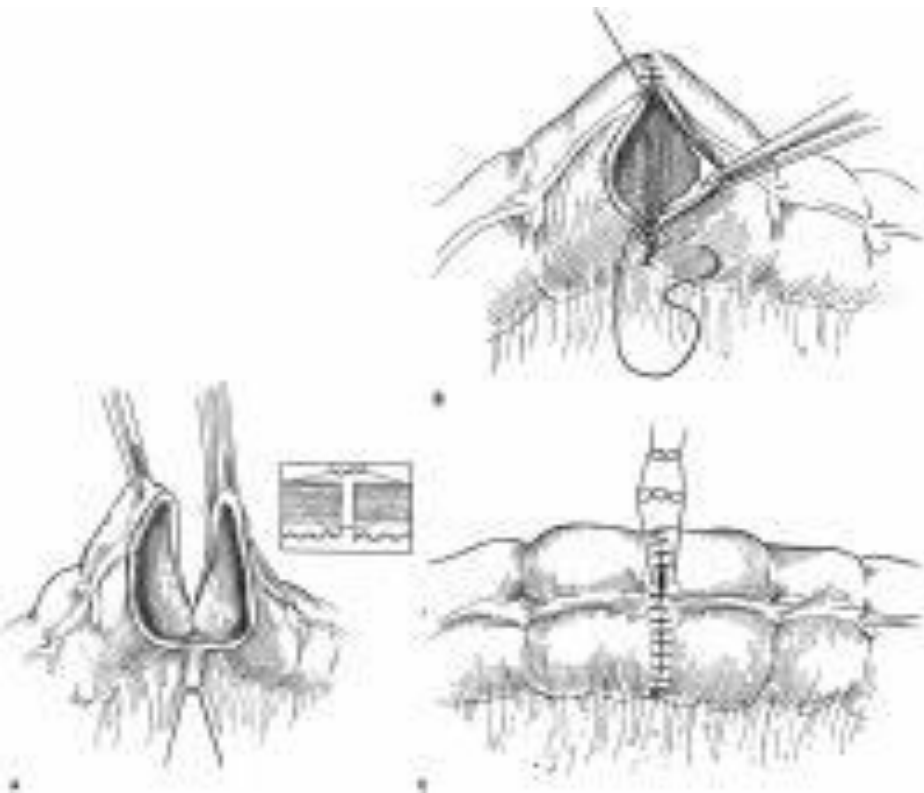

- Burch et al. Ann of Surg. 1999.
- Prospective randomized trial of single-layer continuous vs. two layer interrupted intestinal anastomosis
- NB: Important to invert, 4-6mm seromuscular bites, 5mm advances, larger bites at mesenteric border
- Single layer – similar leak rate (approx 2%), cheaper, faster

Appendix vermiformis

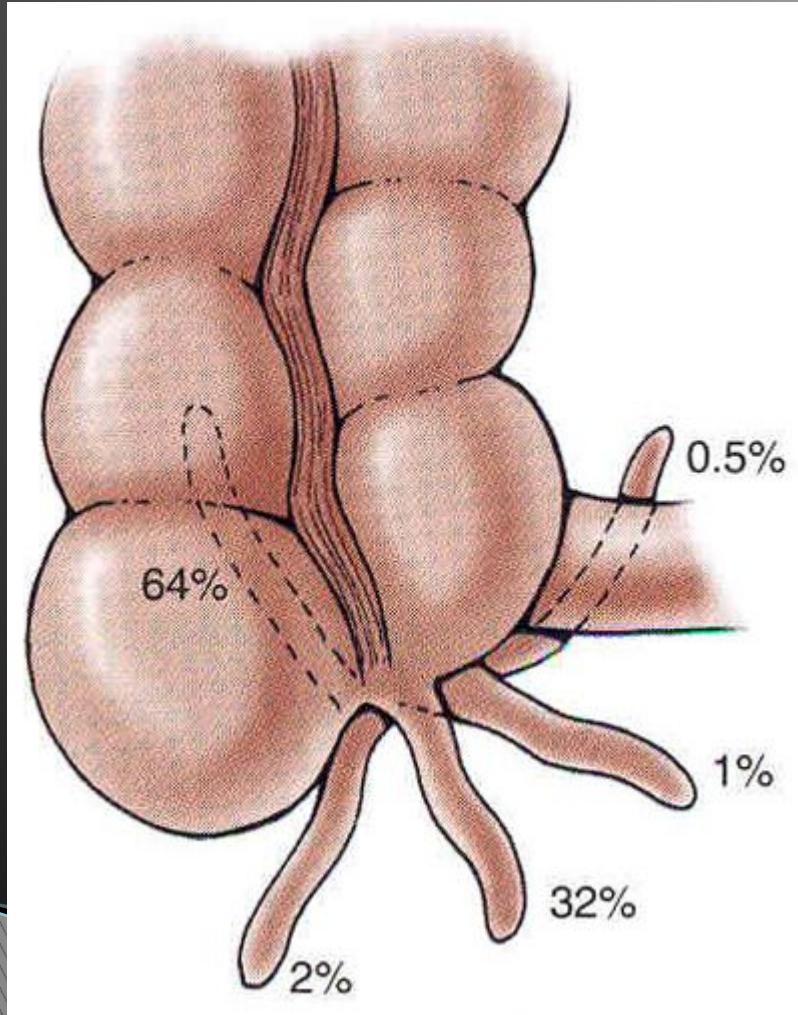

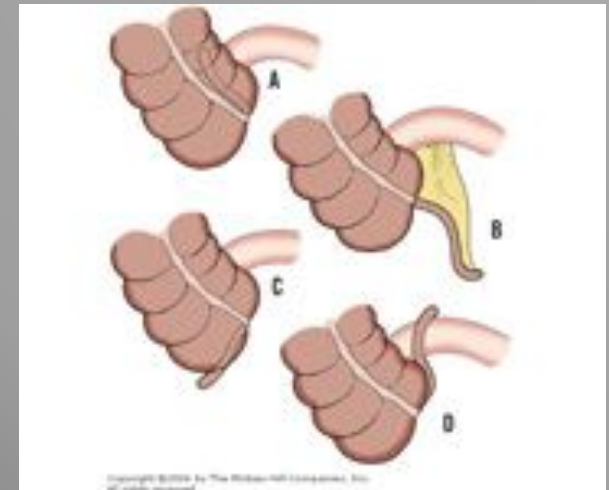

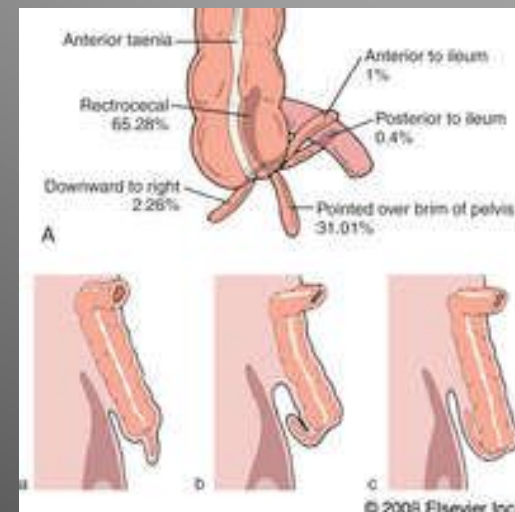

Appendicitis in Pregnancy



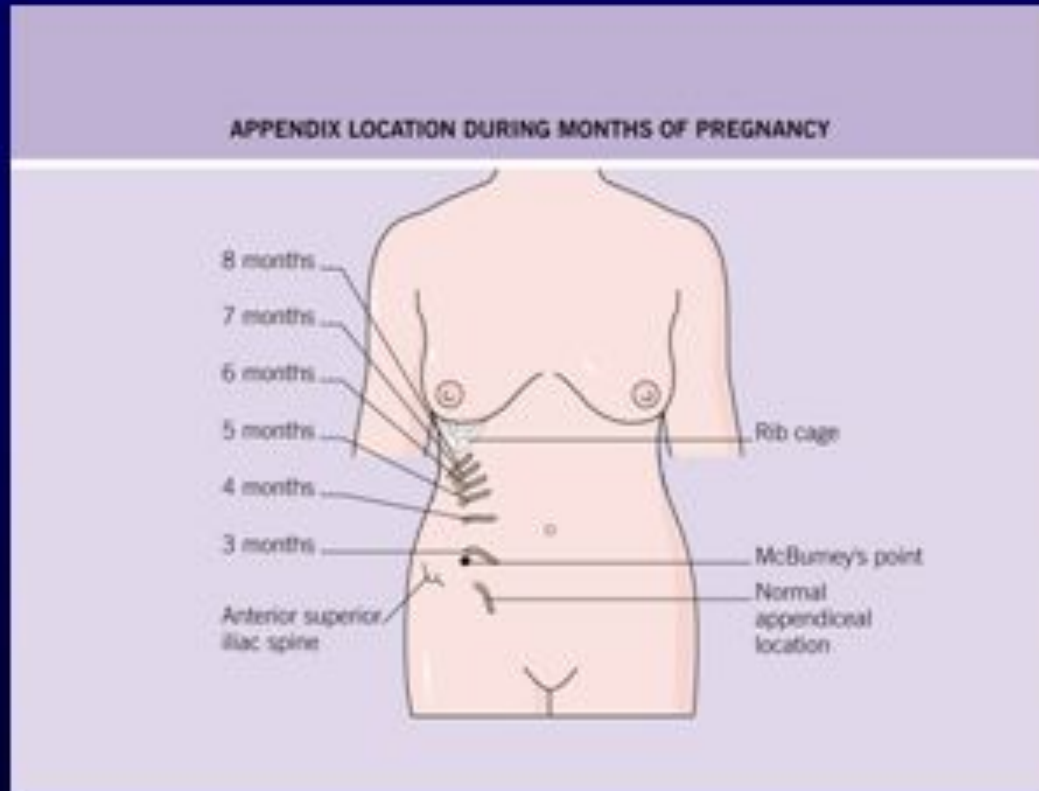

- The caecum was at McBurney's point in 245 (80.9%) patients, pelvic in 45 (14.9%) and high lying in 13 (4.3%). The appendix was pelvic in 155 (51.2%) patients, pre-ileal in 9 (3.0%), para-caecal in 11 (3.6%), post-ileal in 67 (22.1%) and retrocaecal in 61 (20.1%) patients.
- The average length was 8.9 cm in males and 9.4 cms in females. The appendix was commonly found to be retrocaecal (58.3%) or pelvic (21.7%) or paracaecal (11.7%). Anomalies of the appendix were more common in children than adults and occurred in 47% of cases.

Topography of appendix vermiformis and caecum





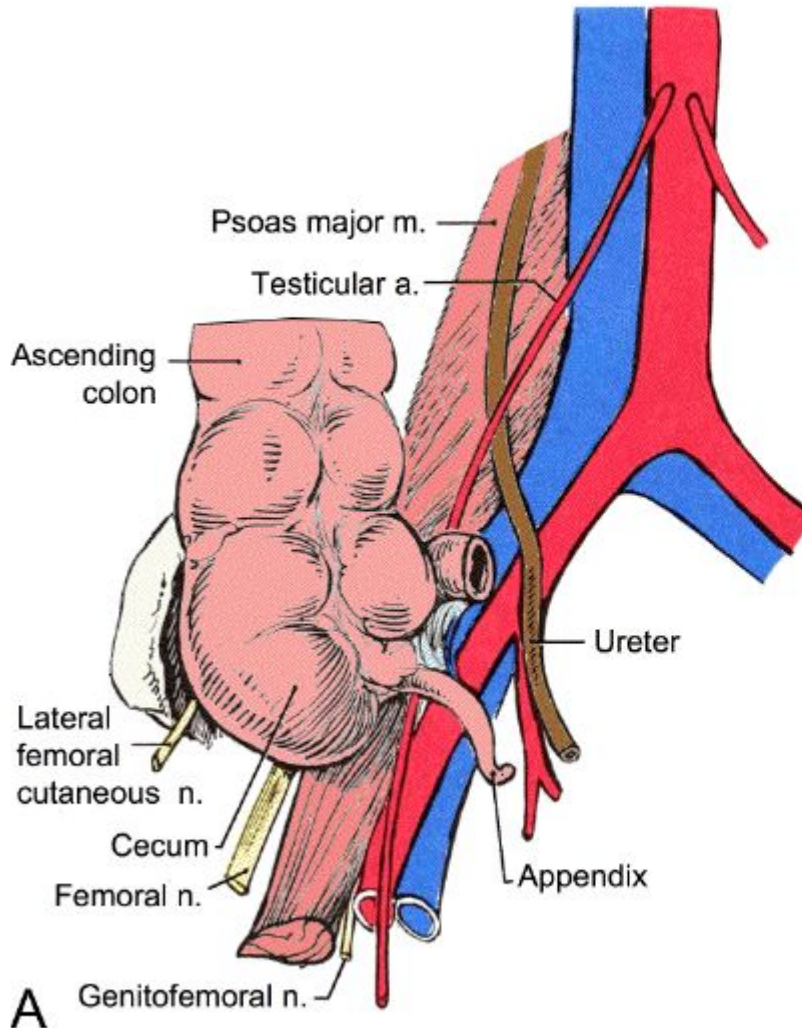

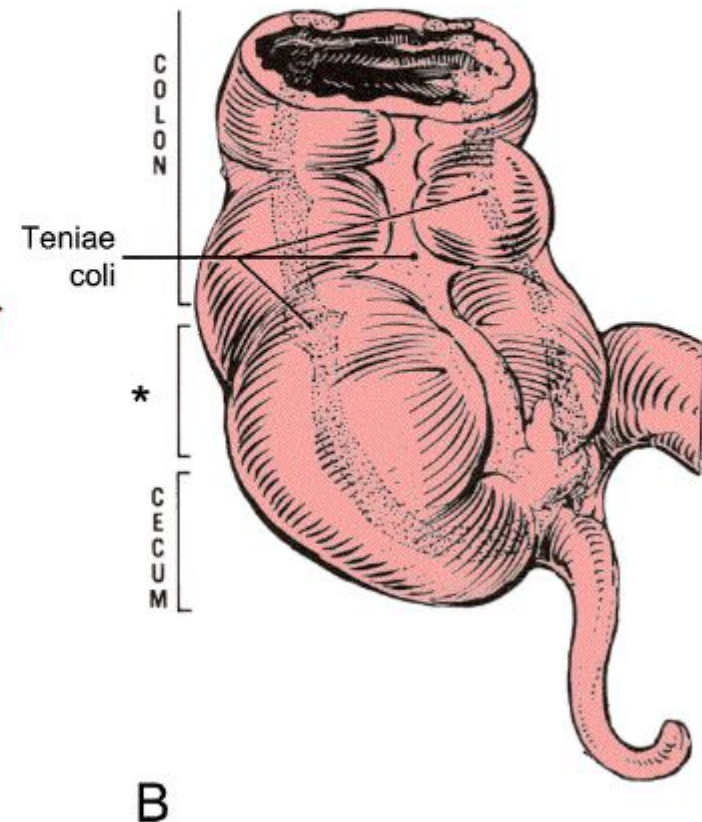

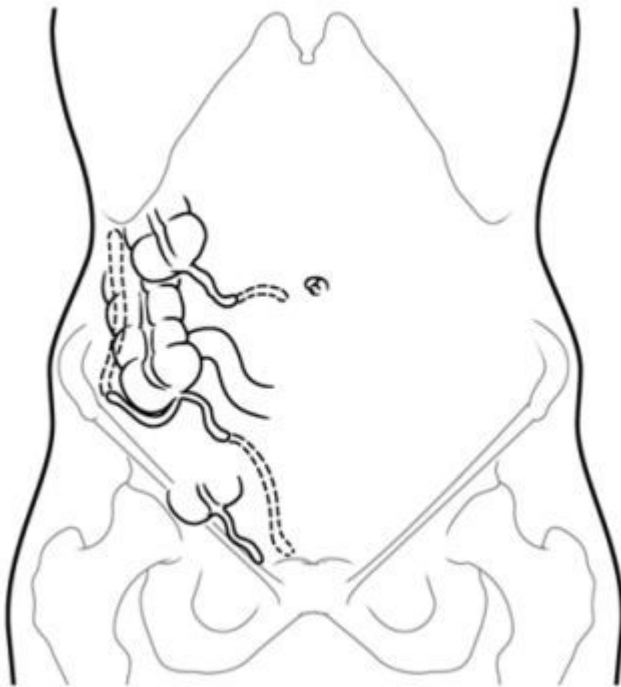

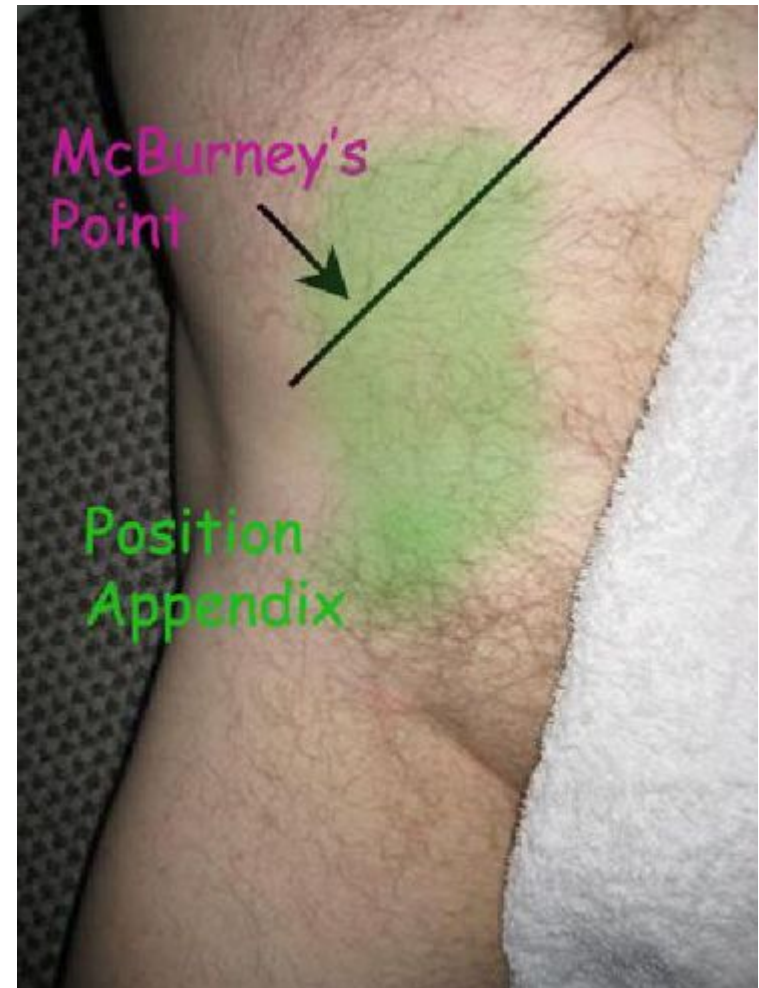

Ulcerative Colitis

Disease Severity

Mild colitis: 20%

Moderate colitis: 71%

Severe colitis: 9%

Acute disease complications

Toxic colitis or megacolon

Perforation

Hemorrhage

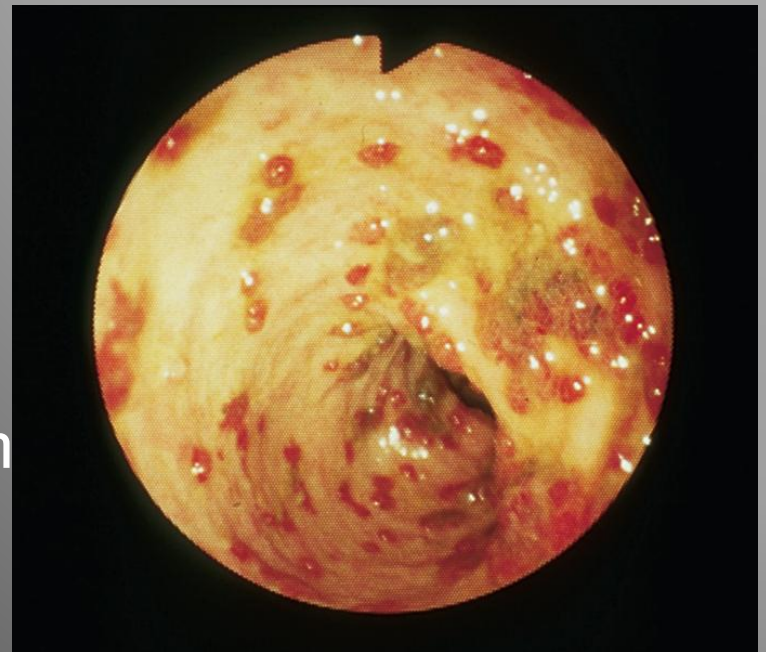

Langholz 1991

Subtotal Colectomy



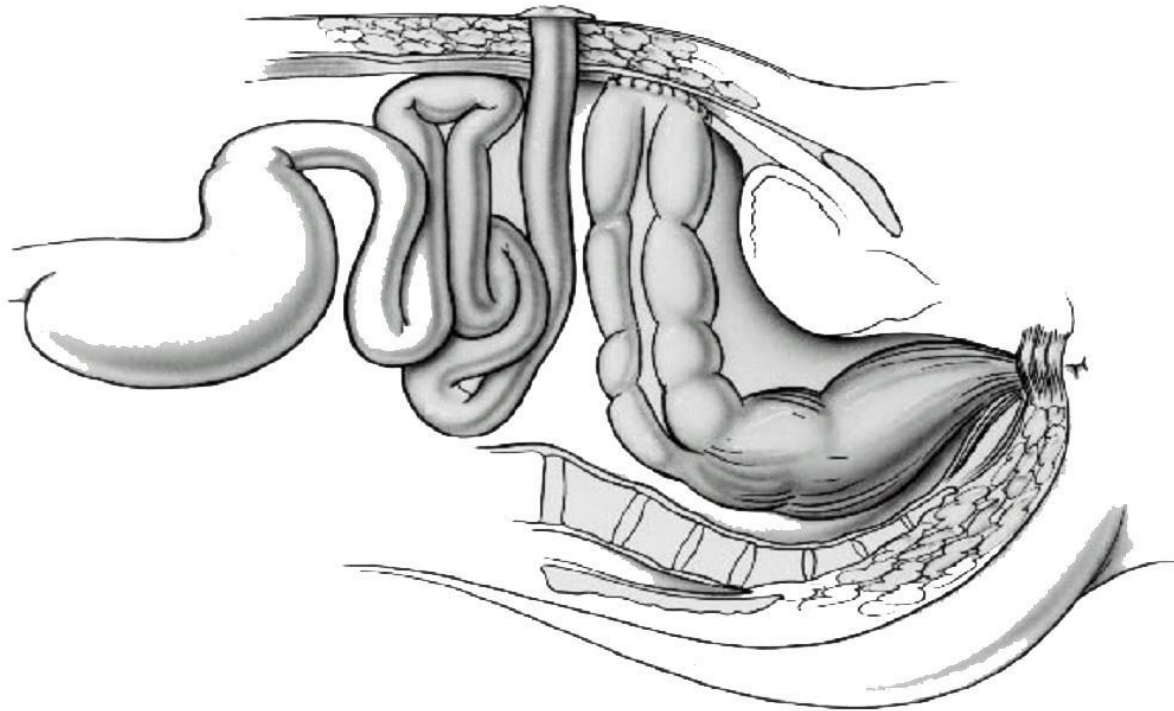

Liver



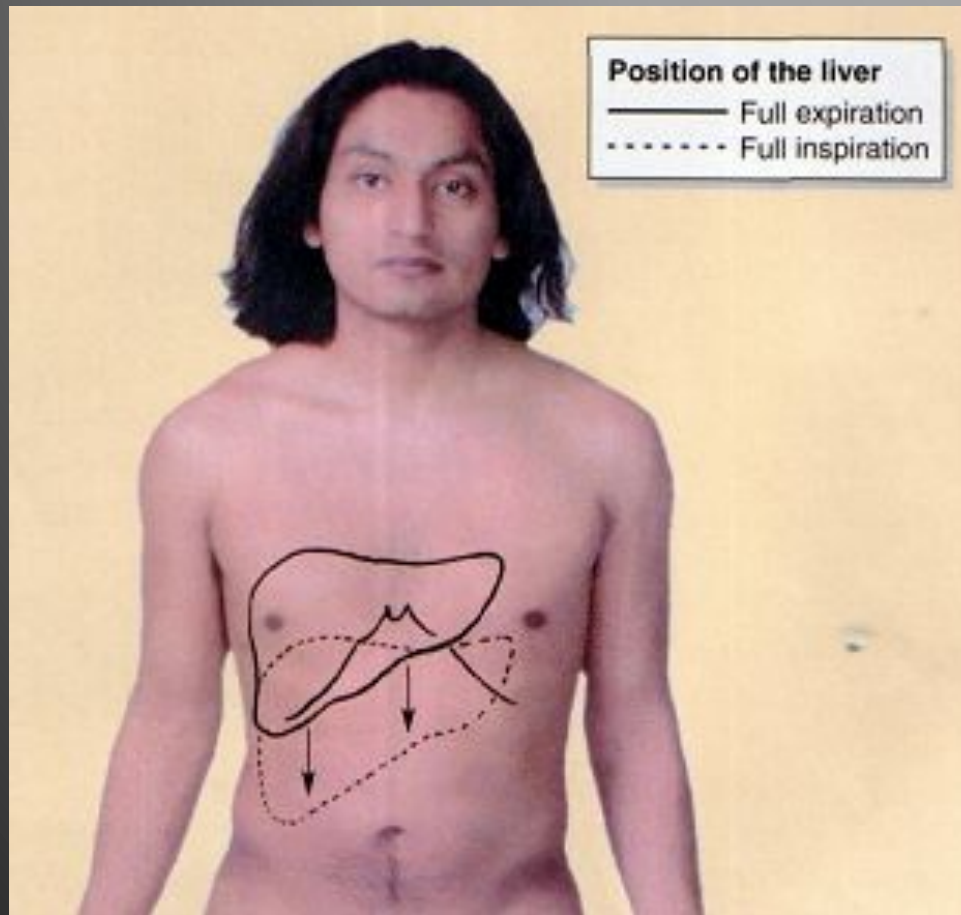

Liver



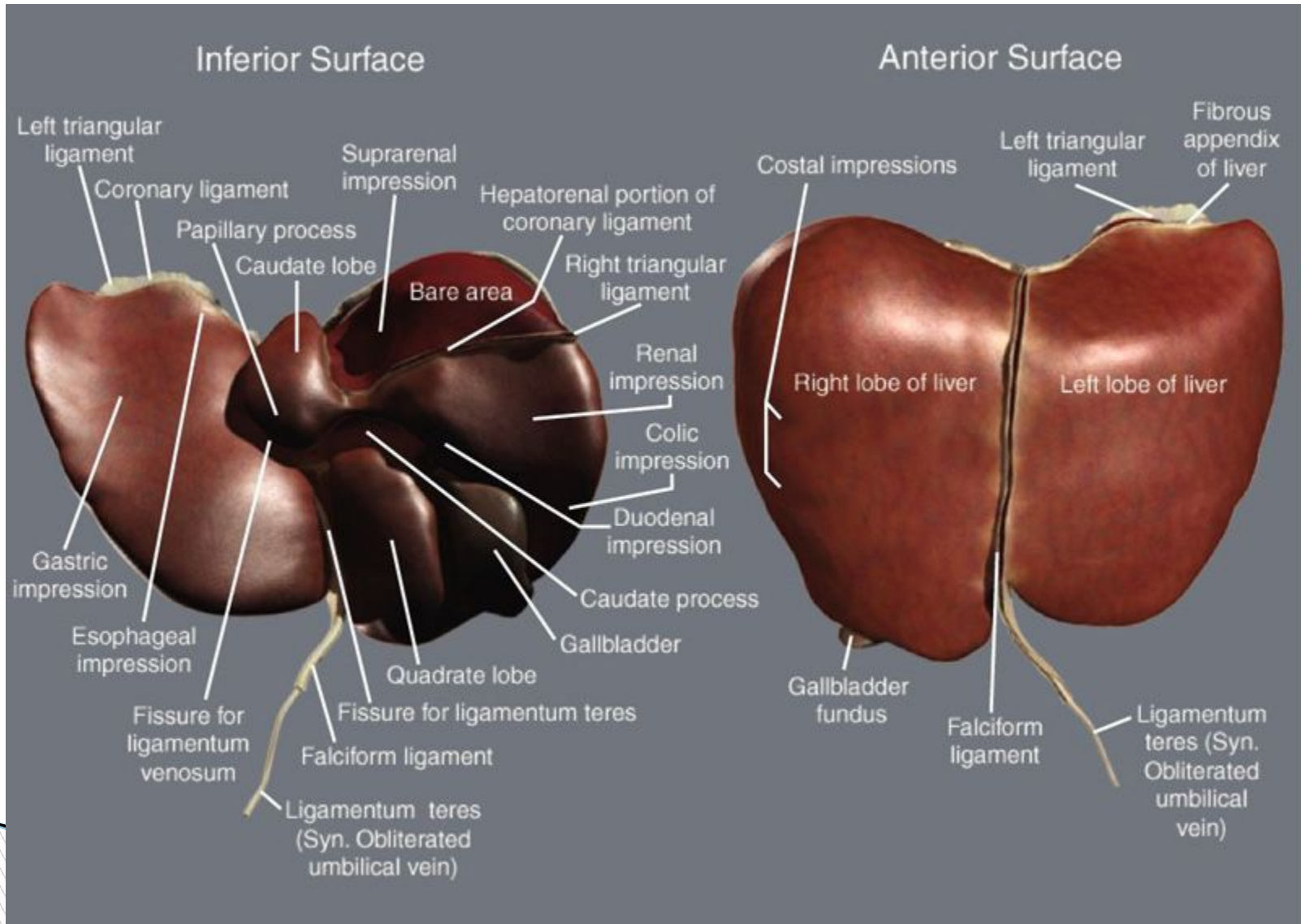

Liver Structure

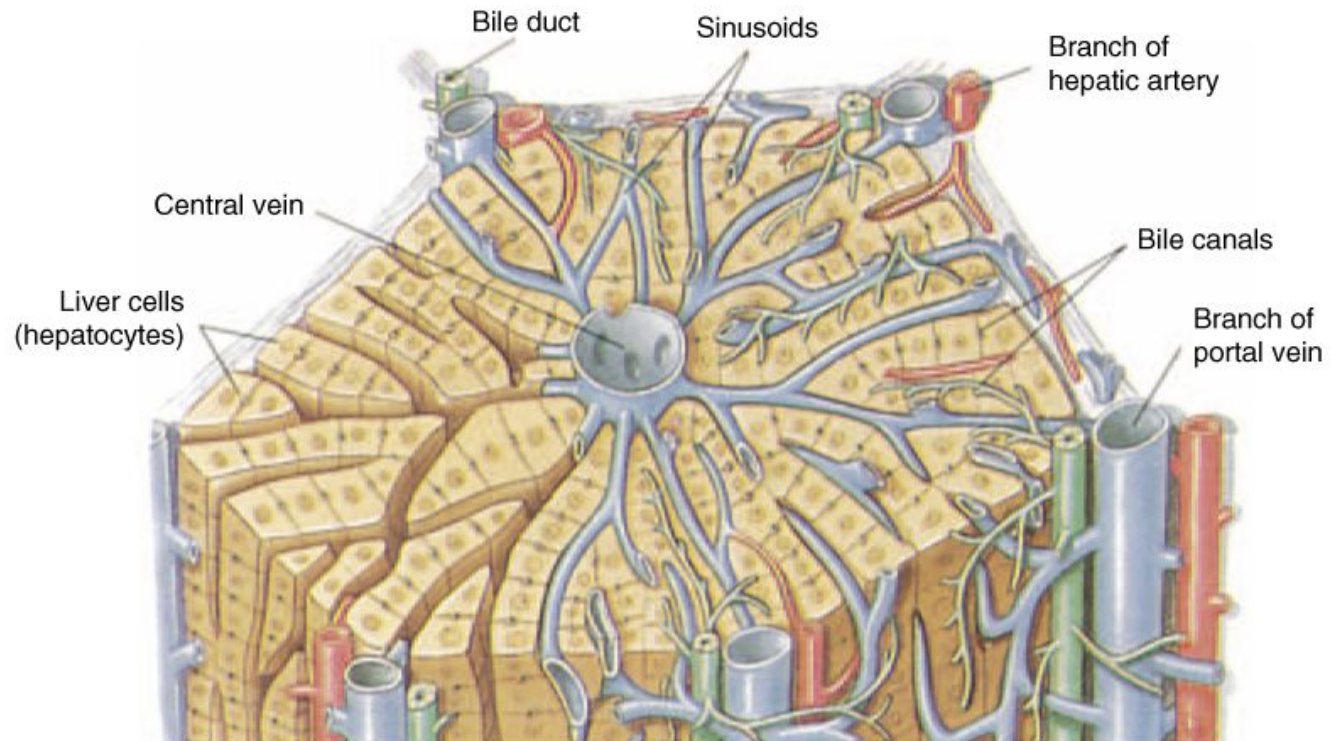

Figure 18-7 Liver structure showing hepatic lobule and hepatic cell. (Credit: Medical and Scientific Illustration.)

Porto-caval anastomoses



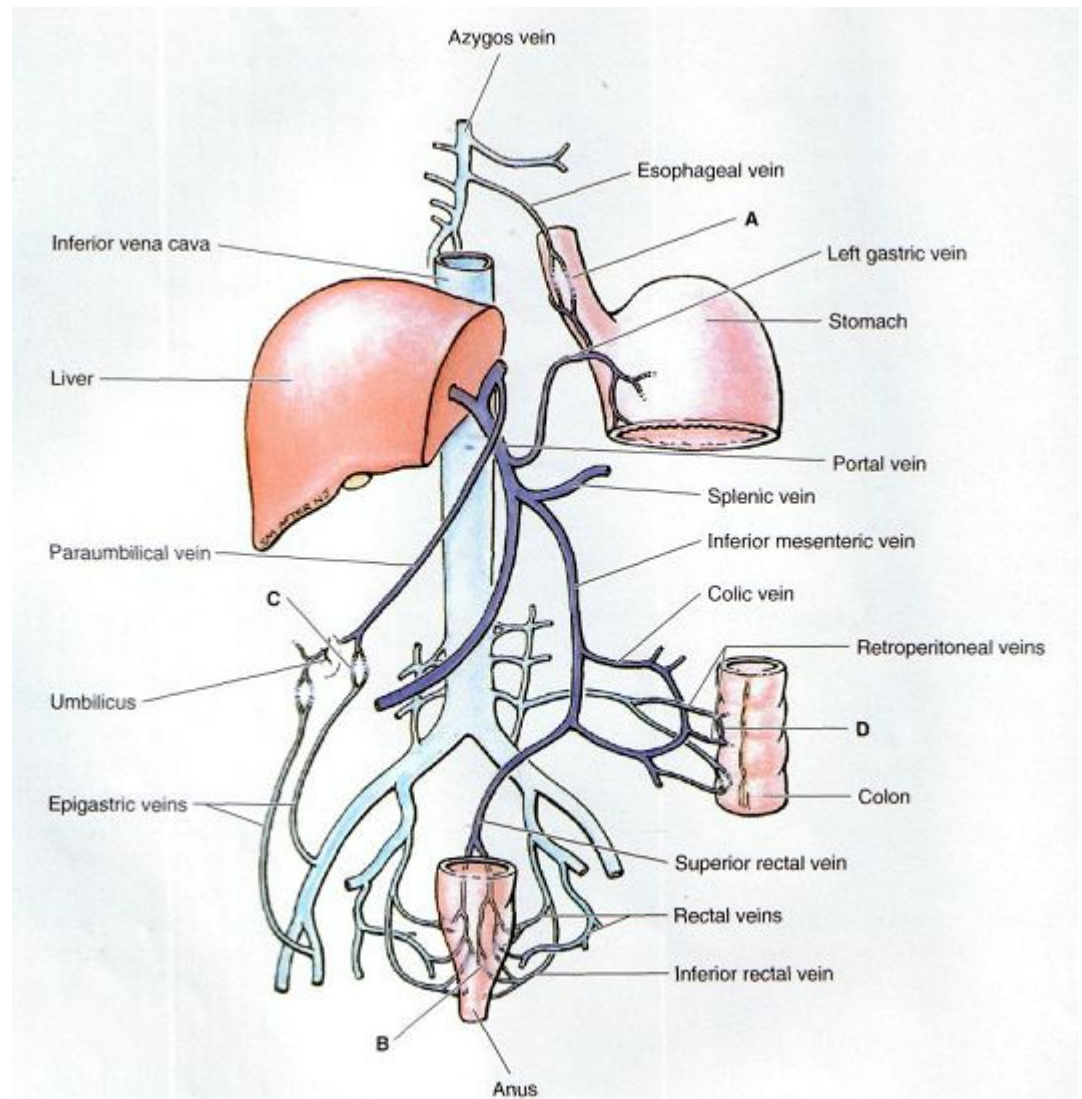

Caput Medusa





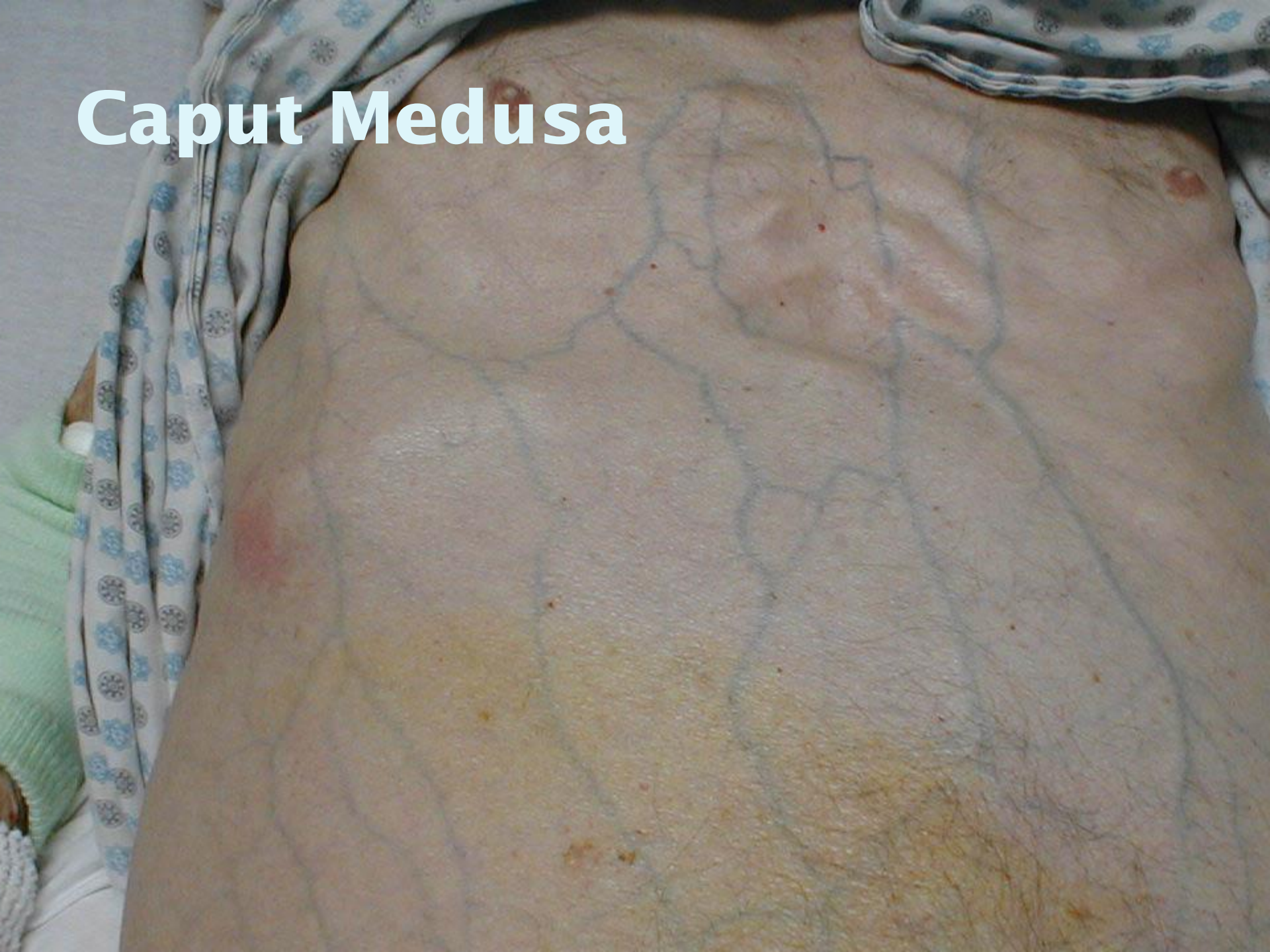

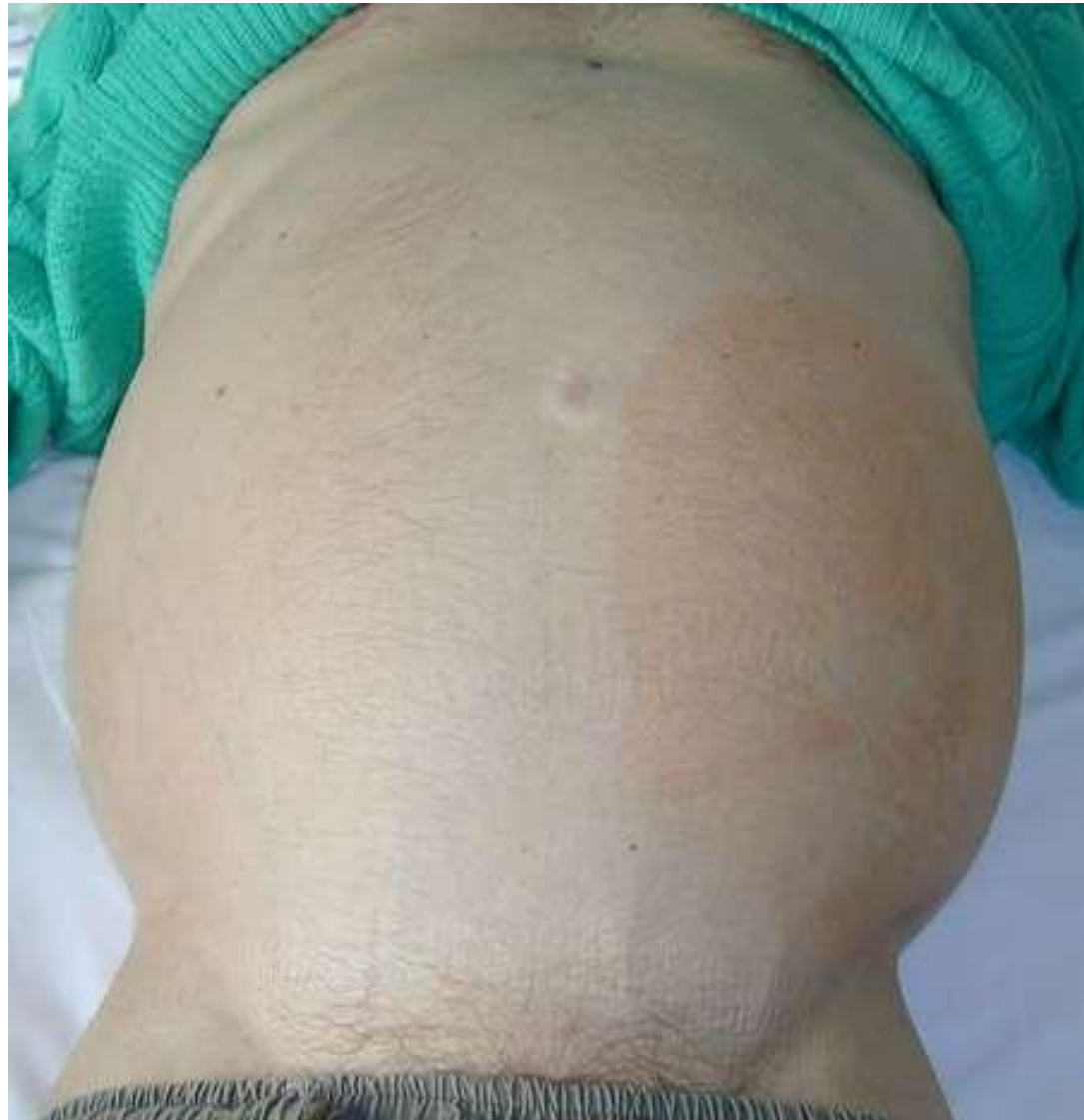

Varices on EGD



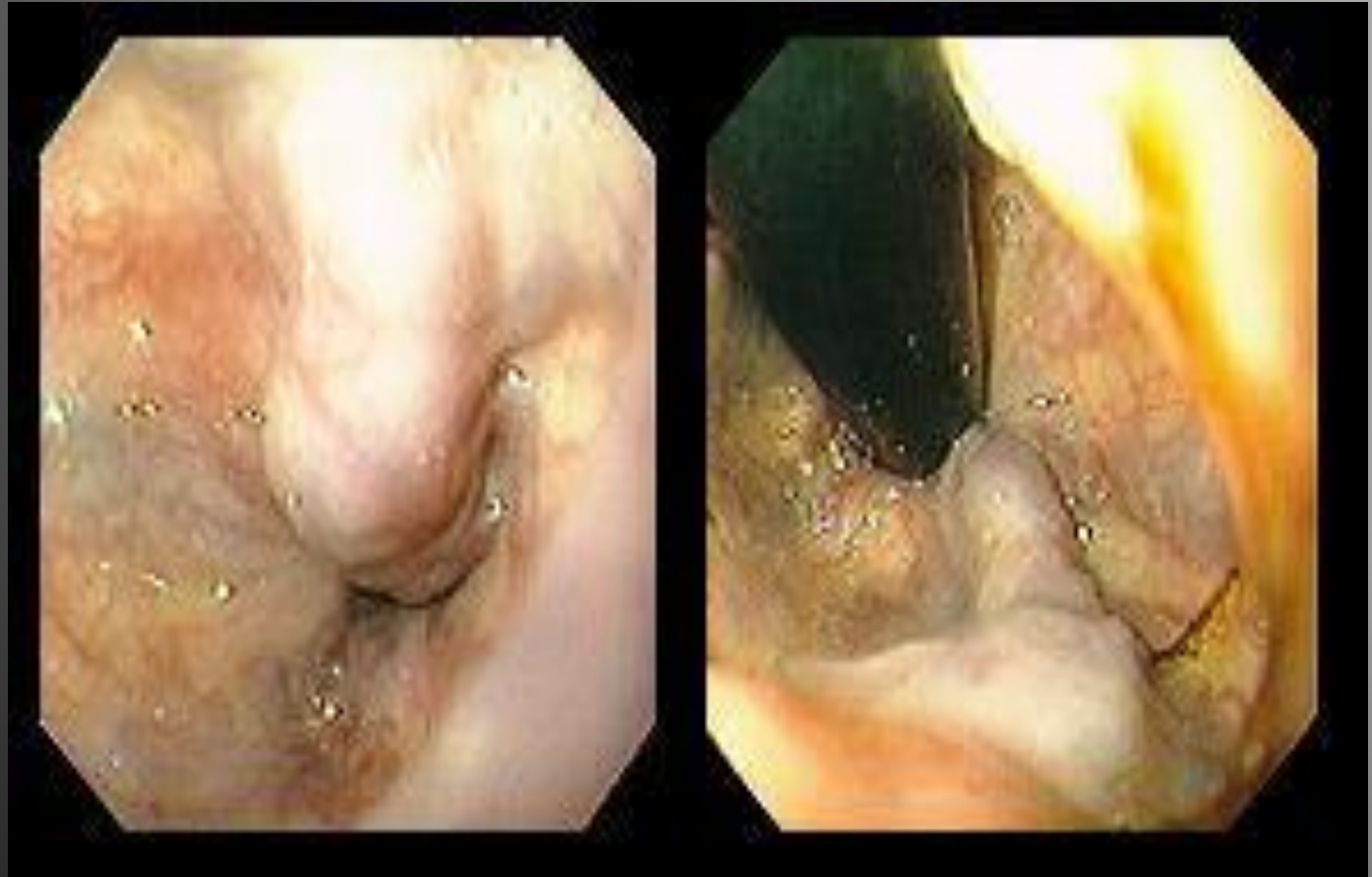

Varix Banding



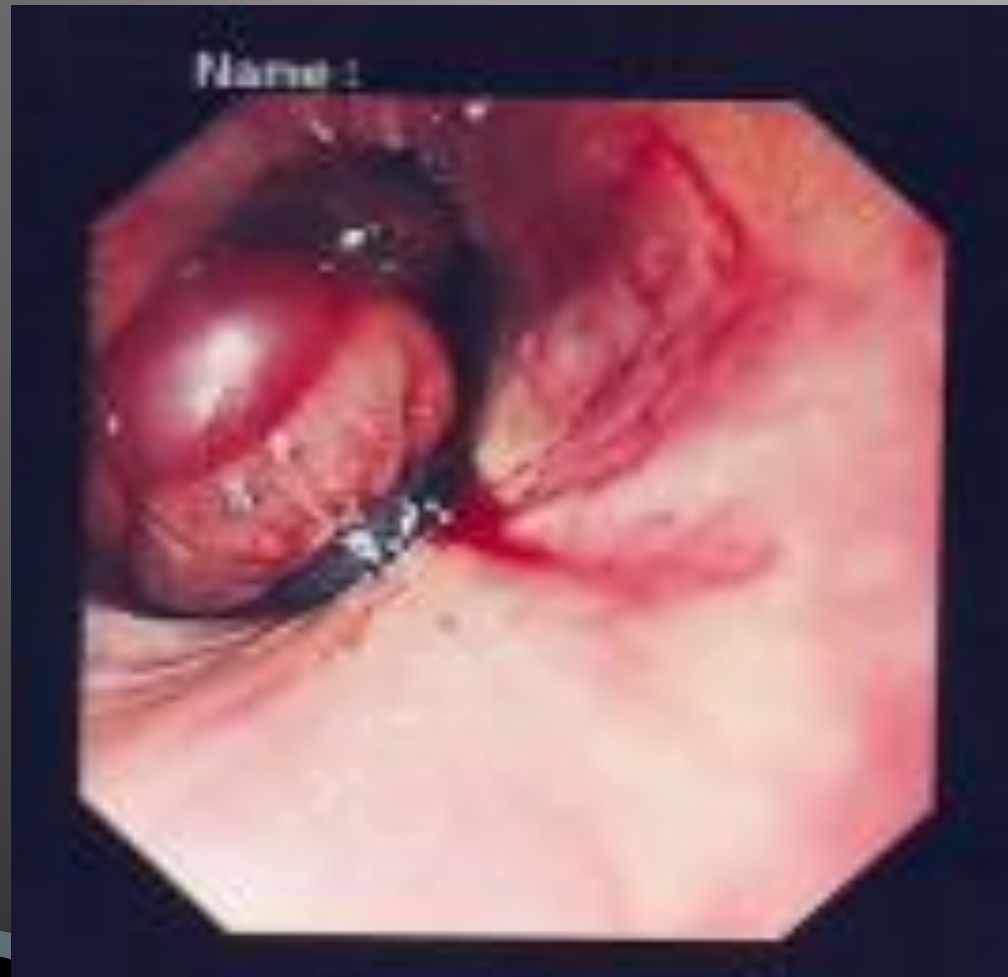

Gall bladder



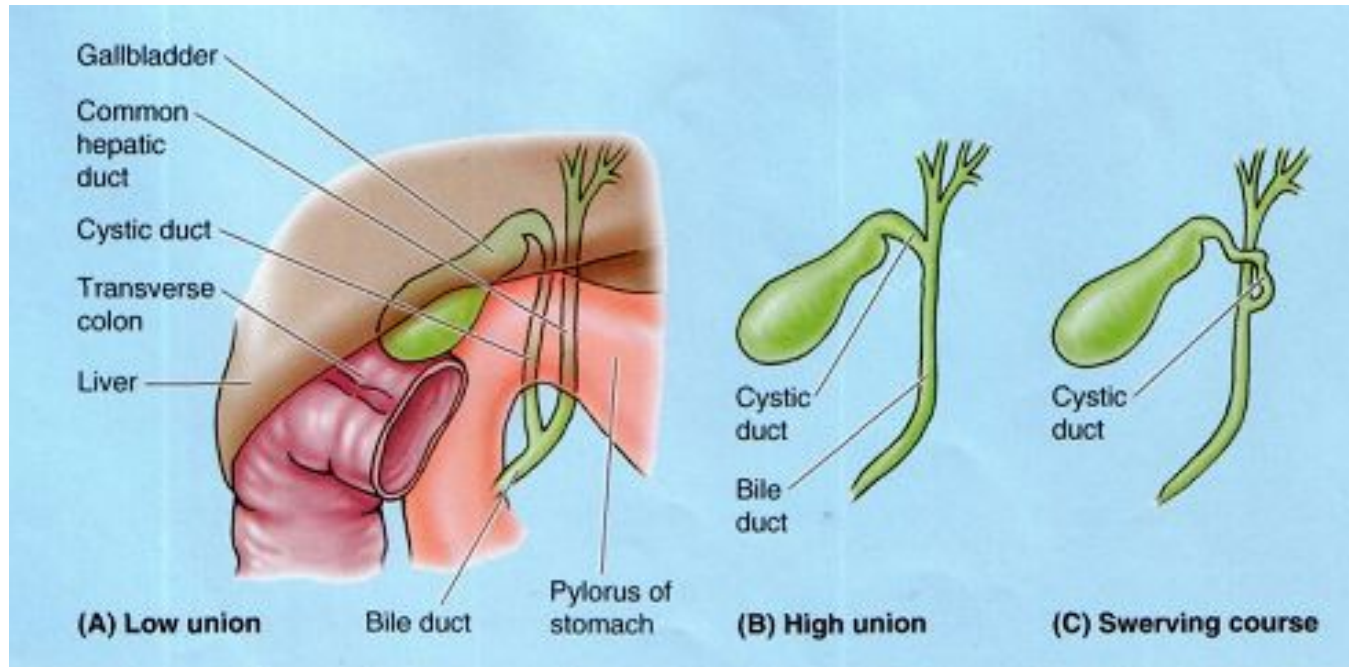

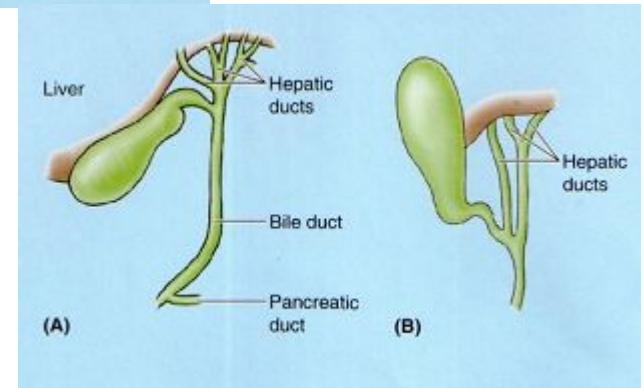

Arteries of the gall bladder



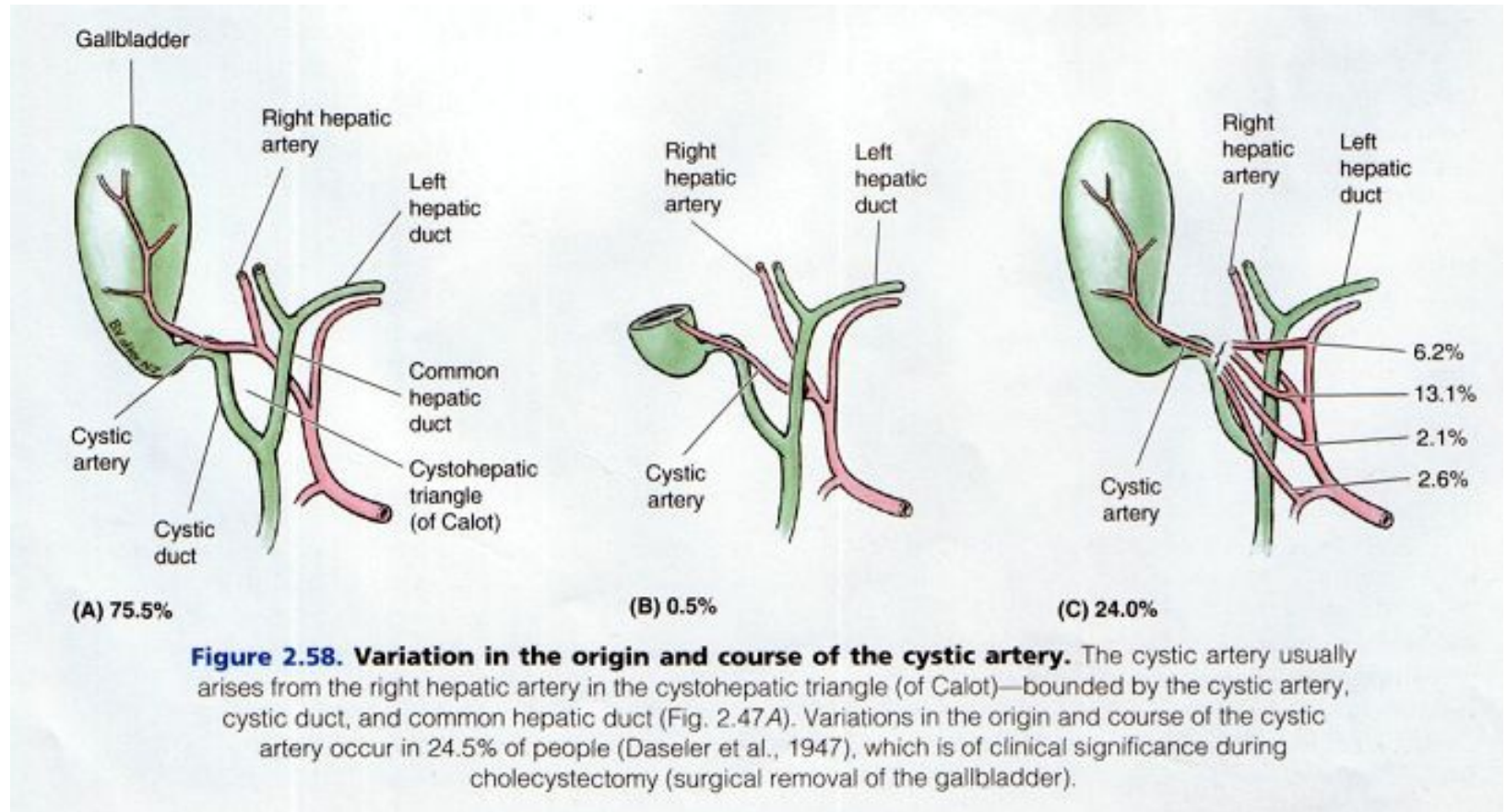

Innervation of gall bladder



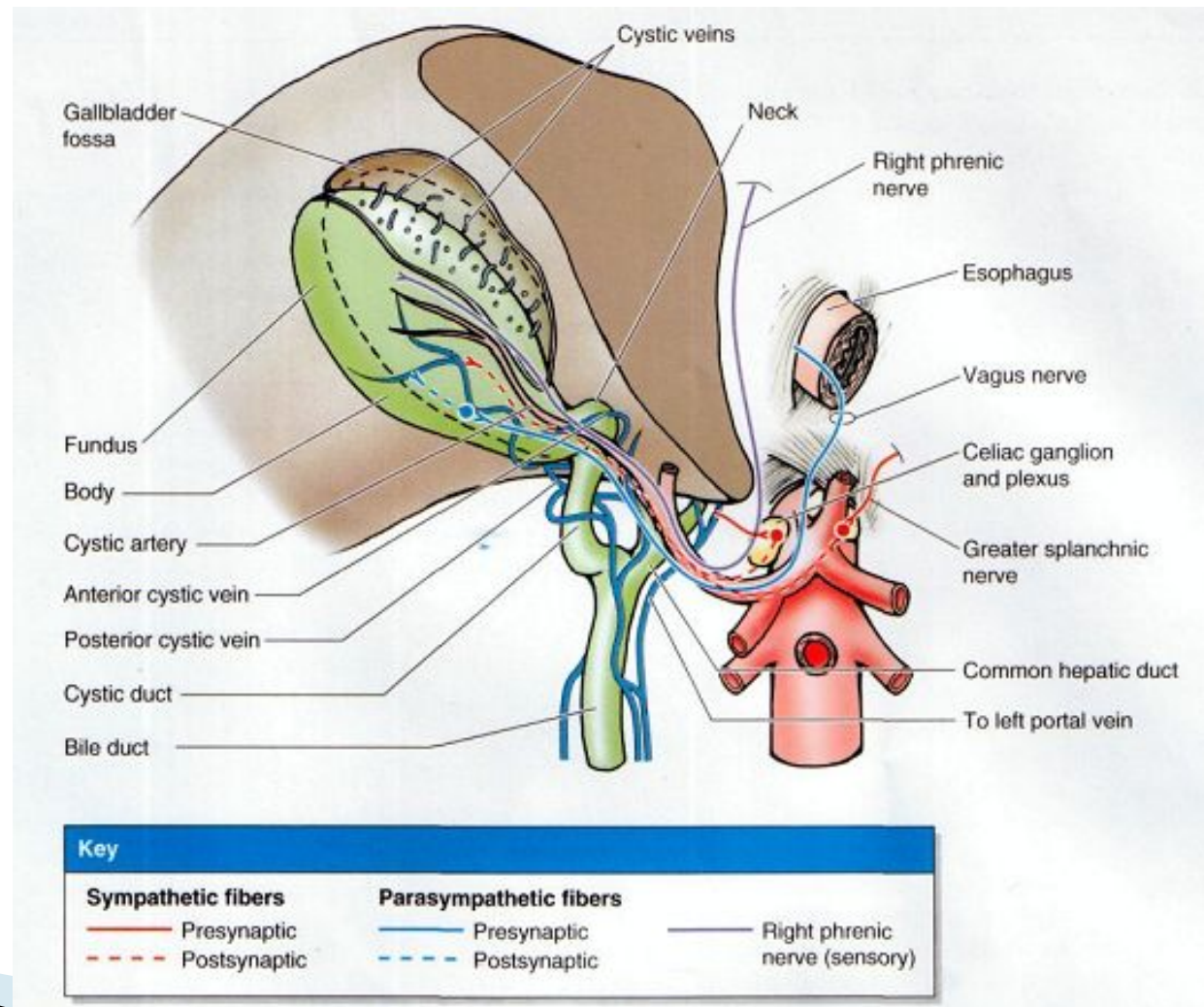

Lymphatic drainage of the gallbladder



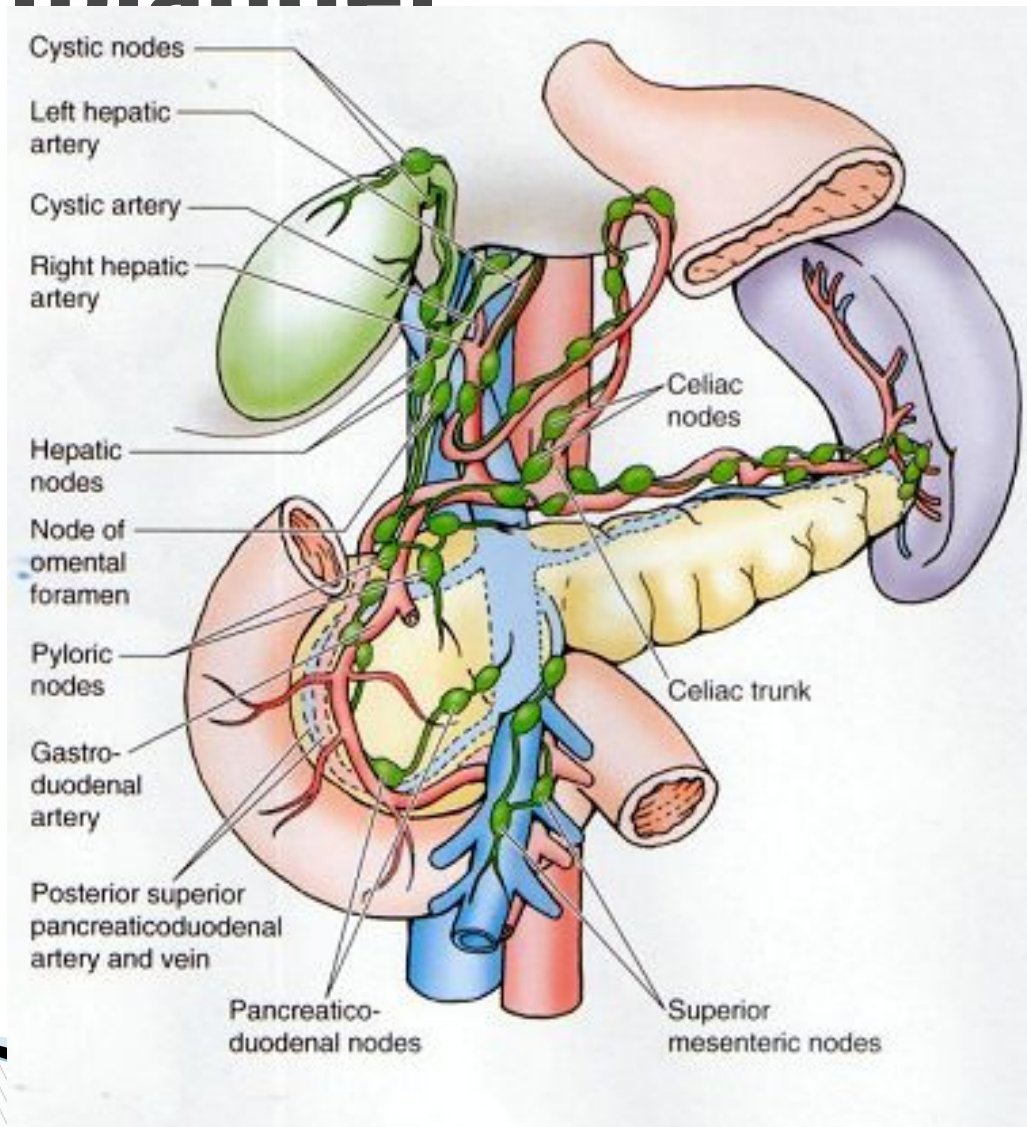

Harvest Time



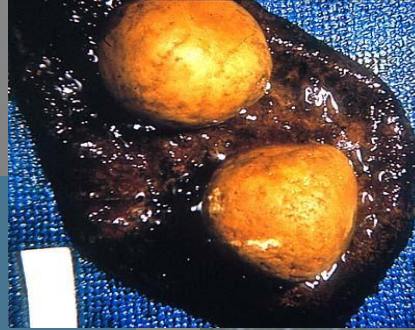

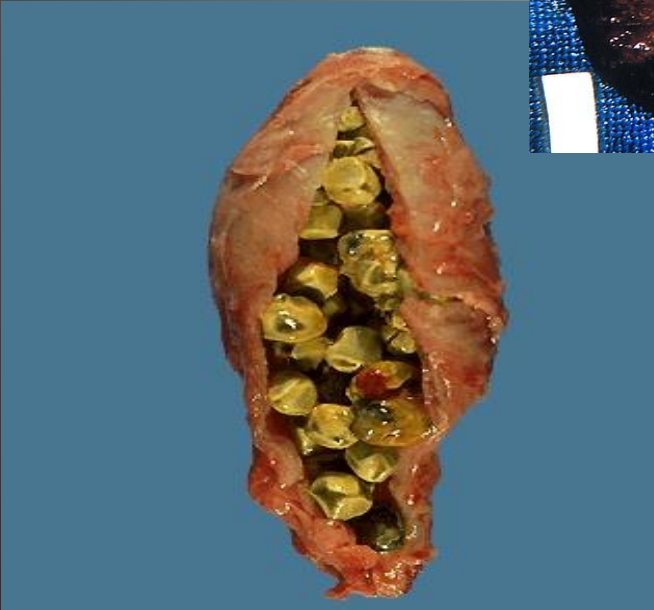

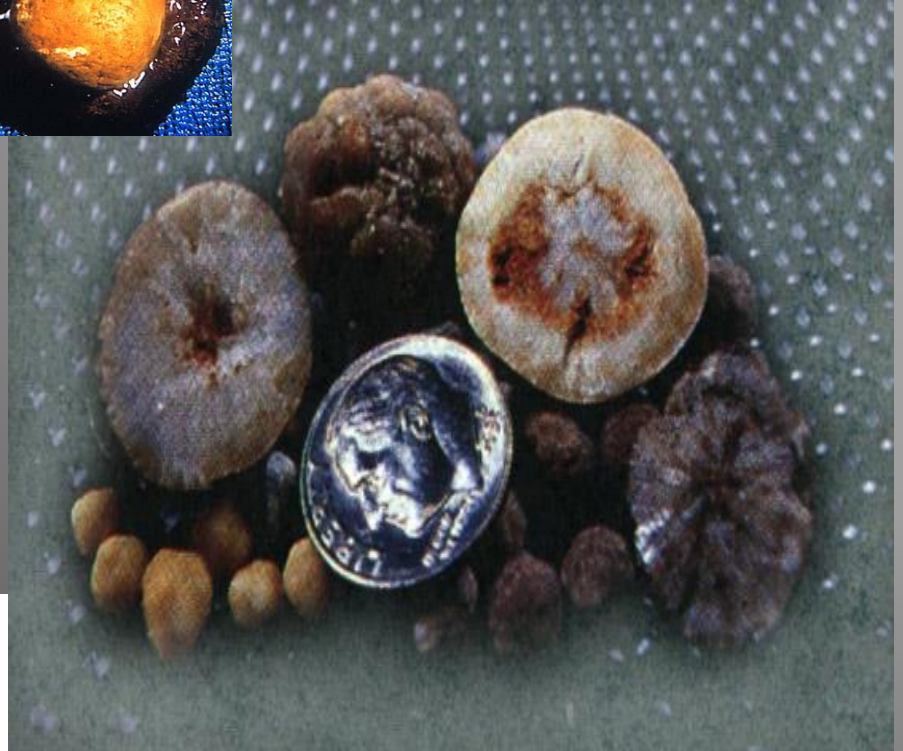

CT Scan



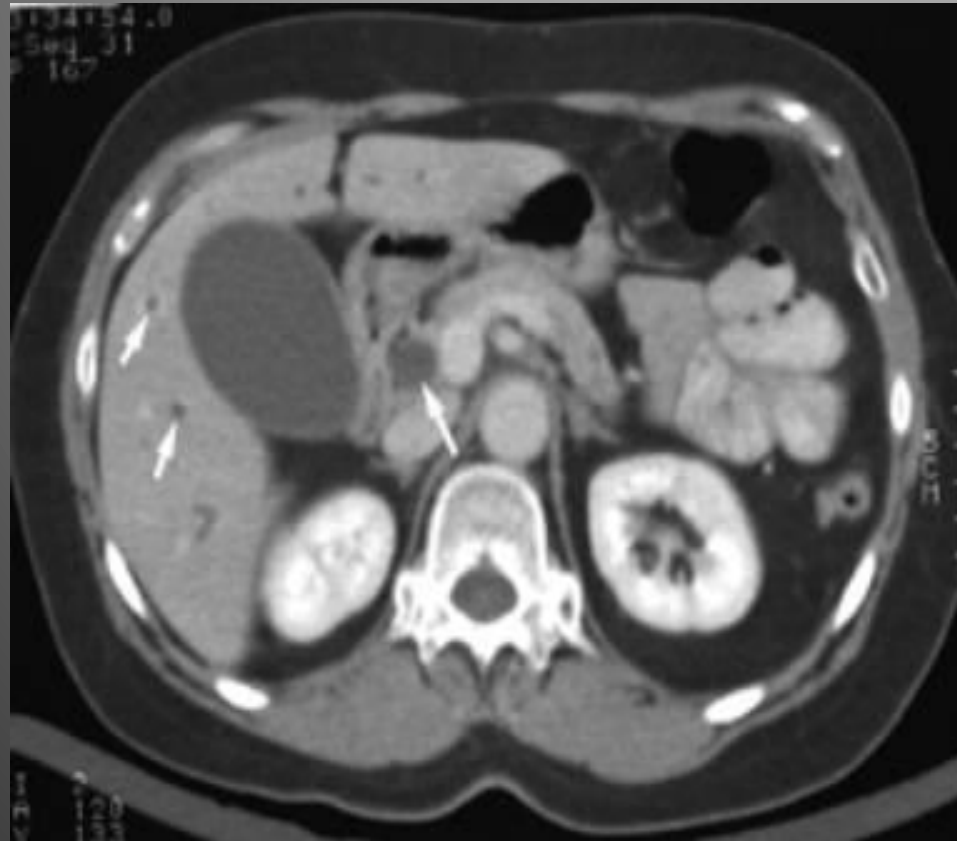

Plain Films



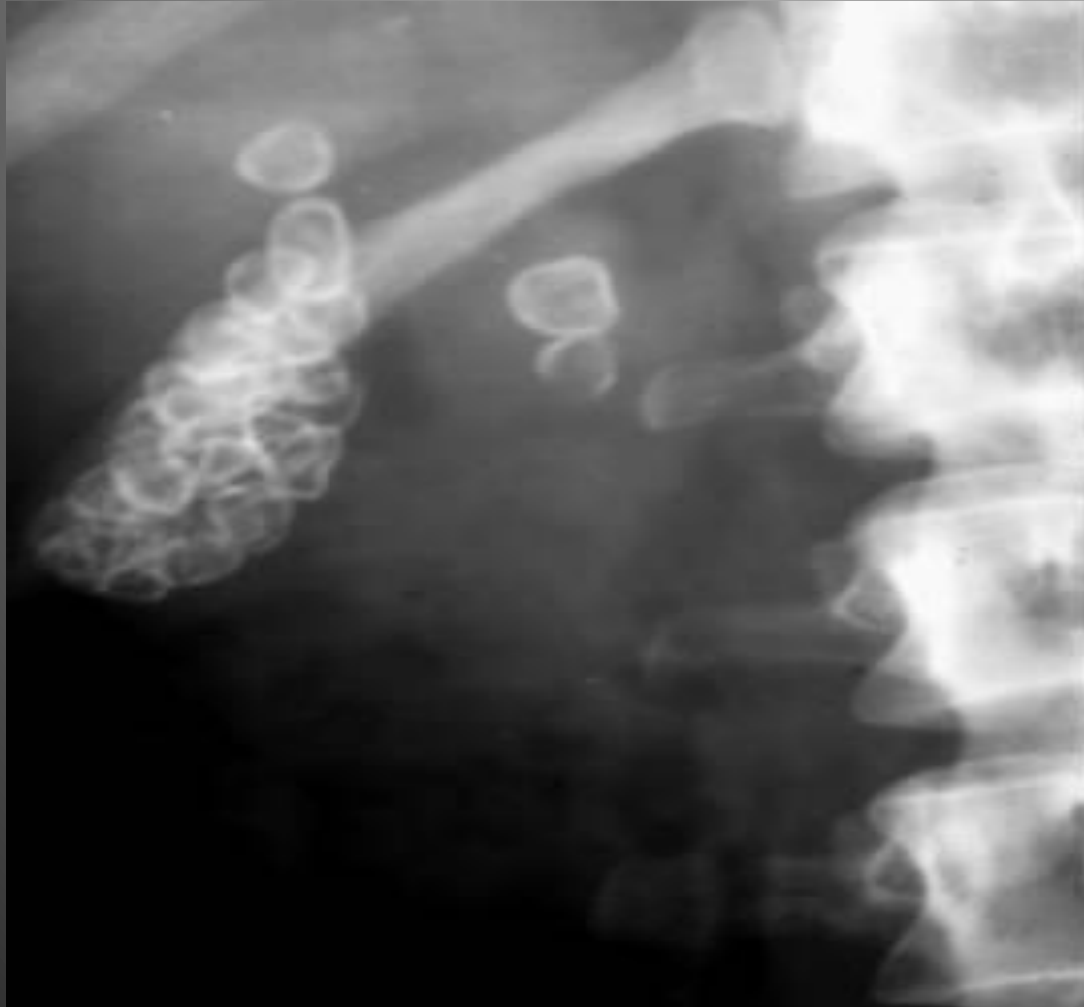

Ultrasound



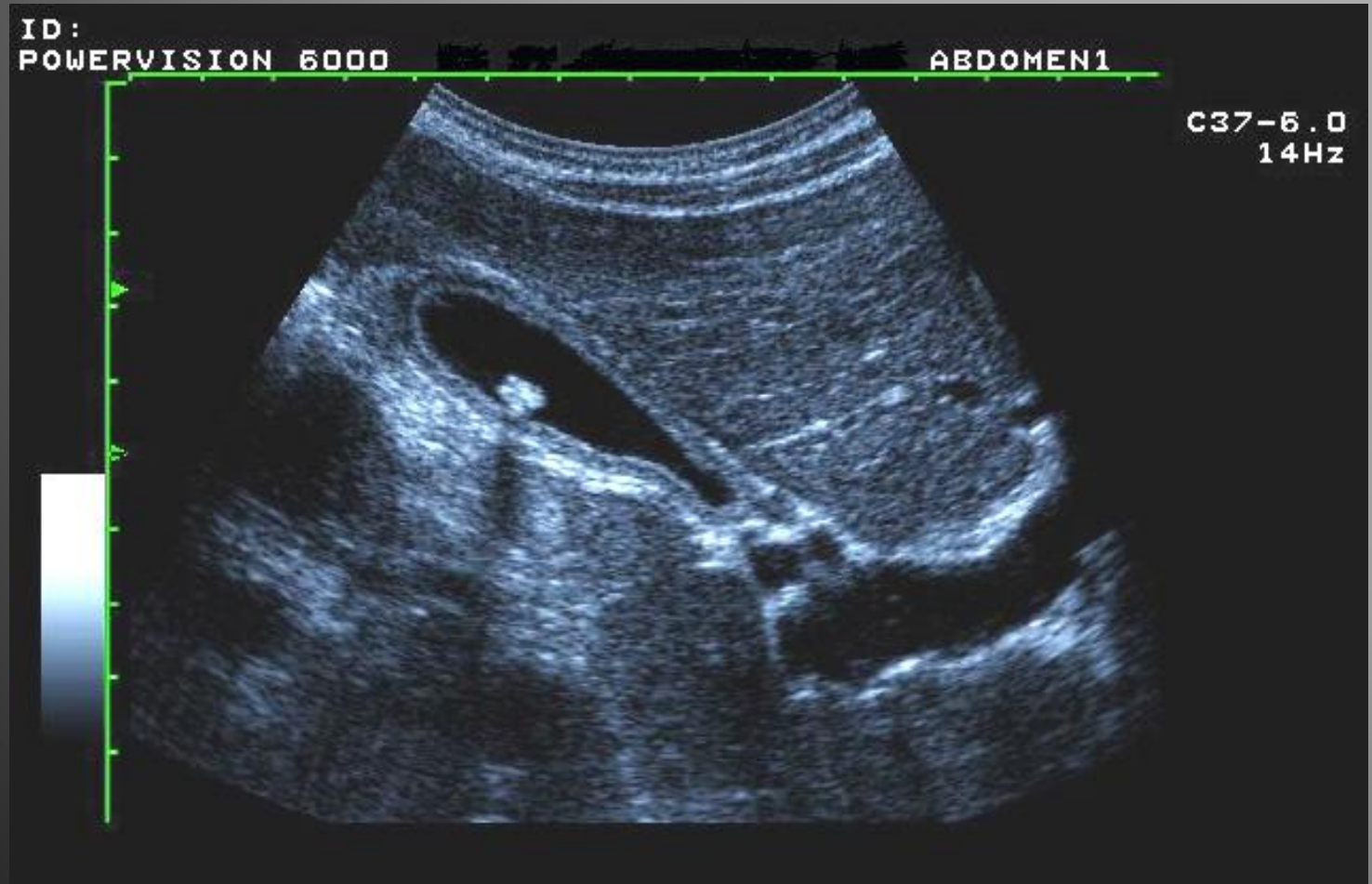

Laparoscopic Cholecystectomy



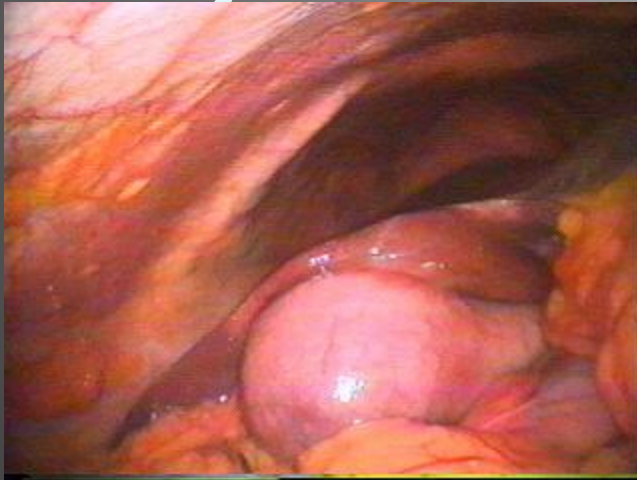

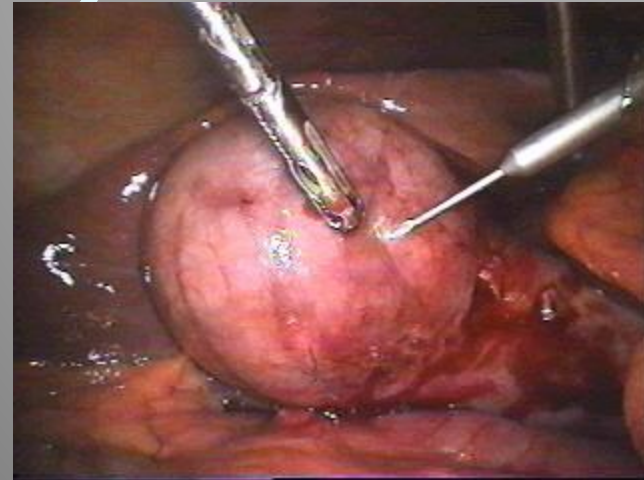

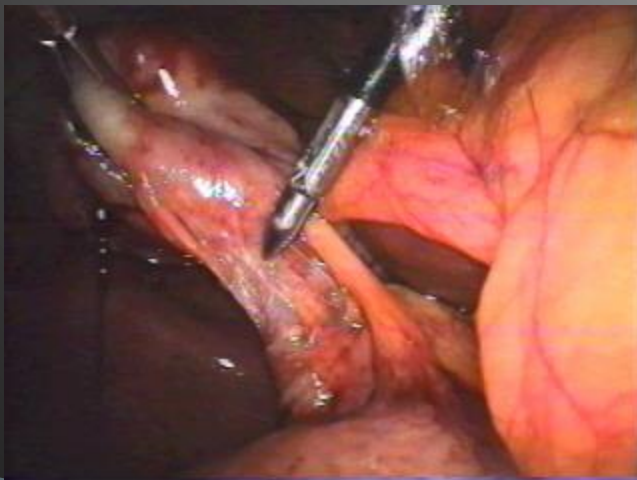

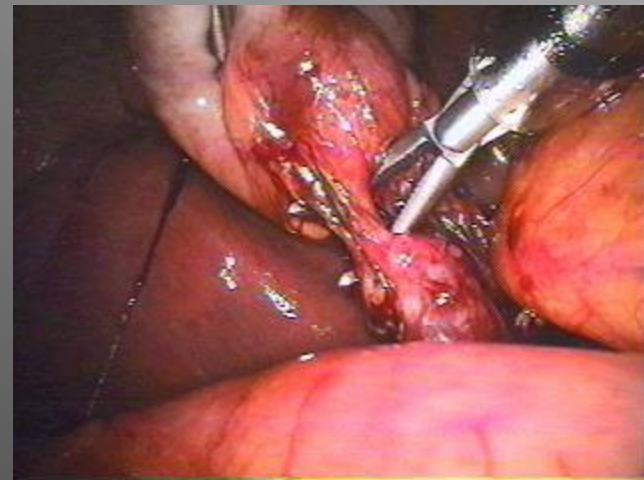

cancer



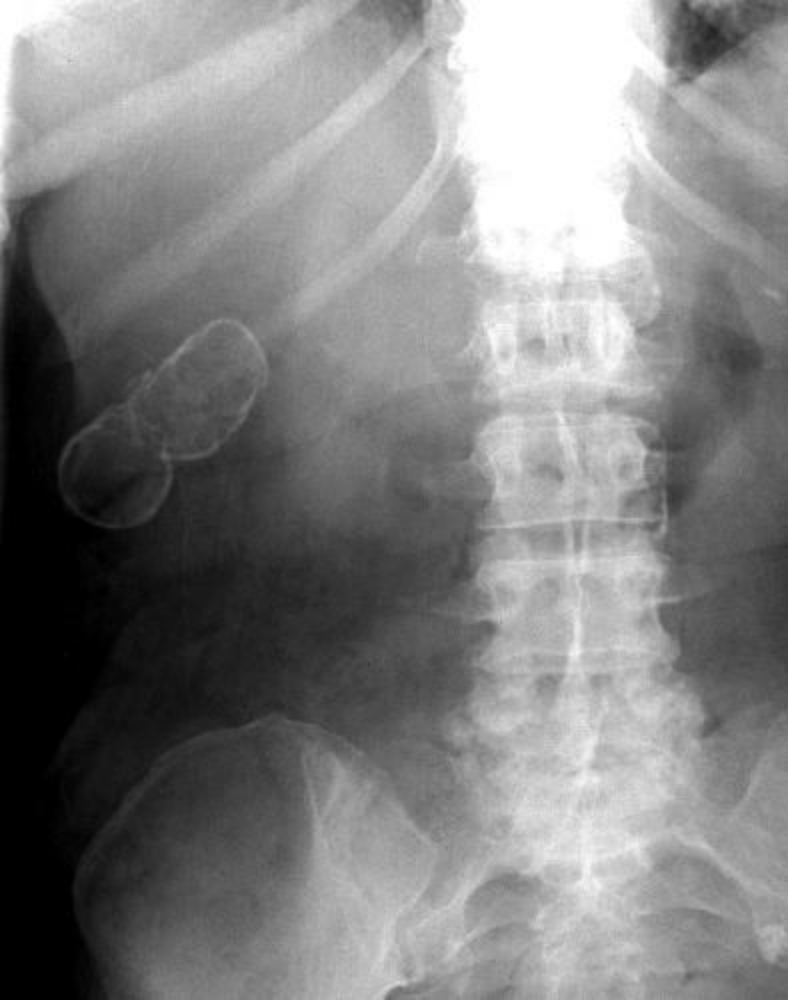

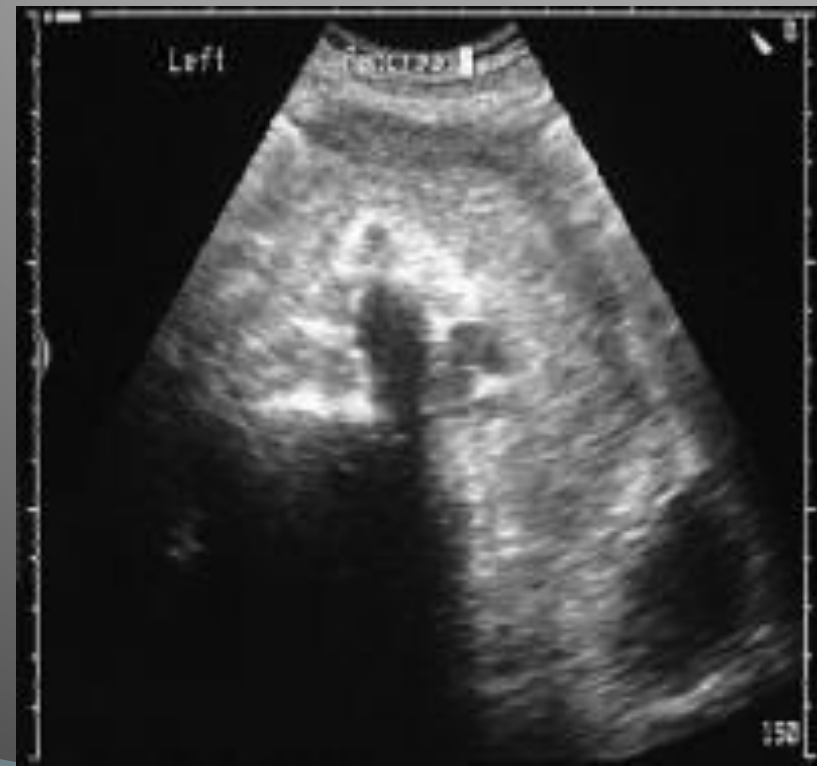

Surgical Options

- Simple cholecystectomy
 - Radical cholecystectomy
 - Radical chole w/ anatomic liver resection
 - Radical chole w/ Whipple
- 